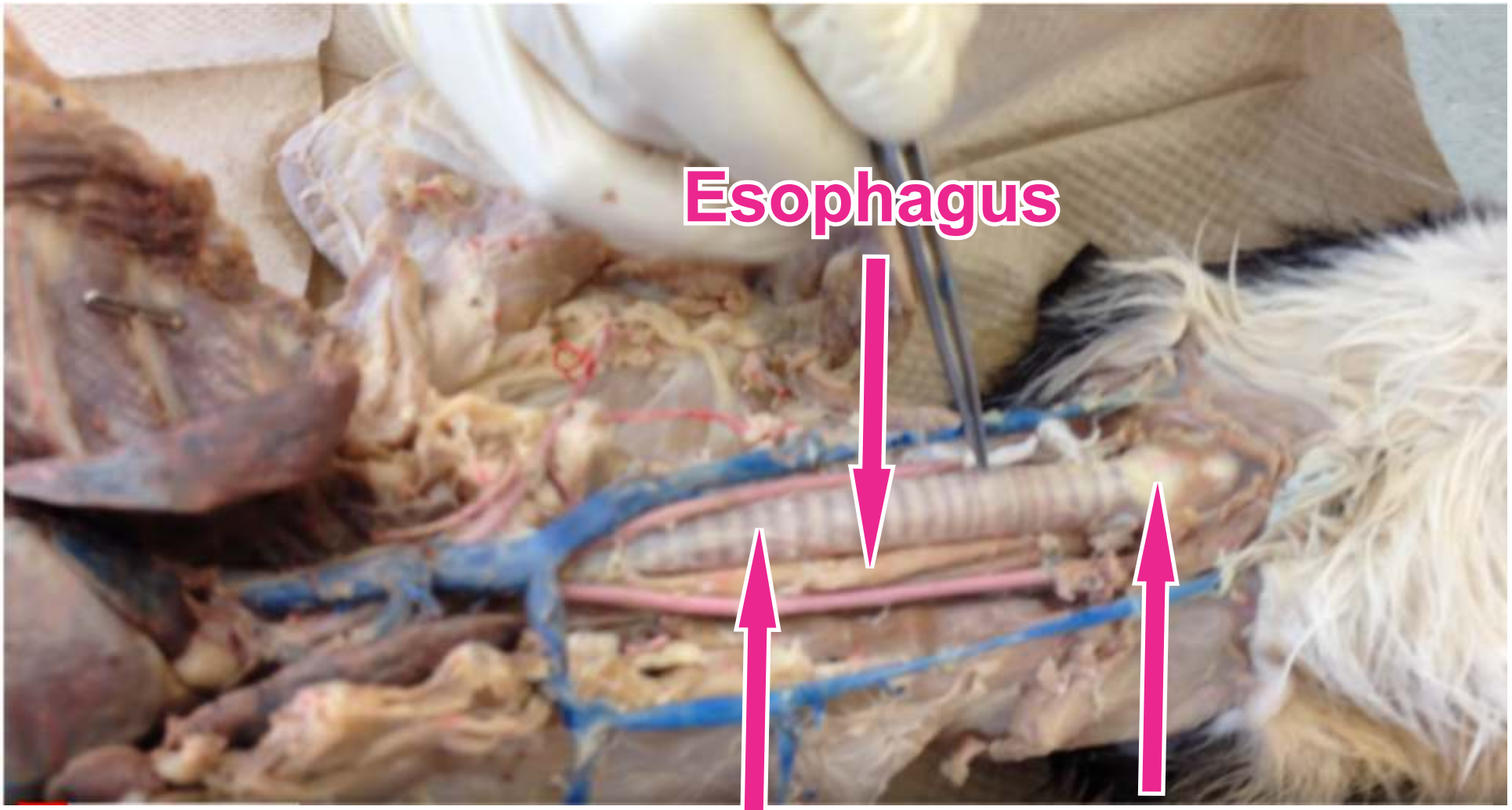
Esophagus
Trachea
Larynx

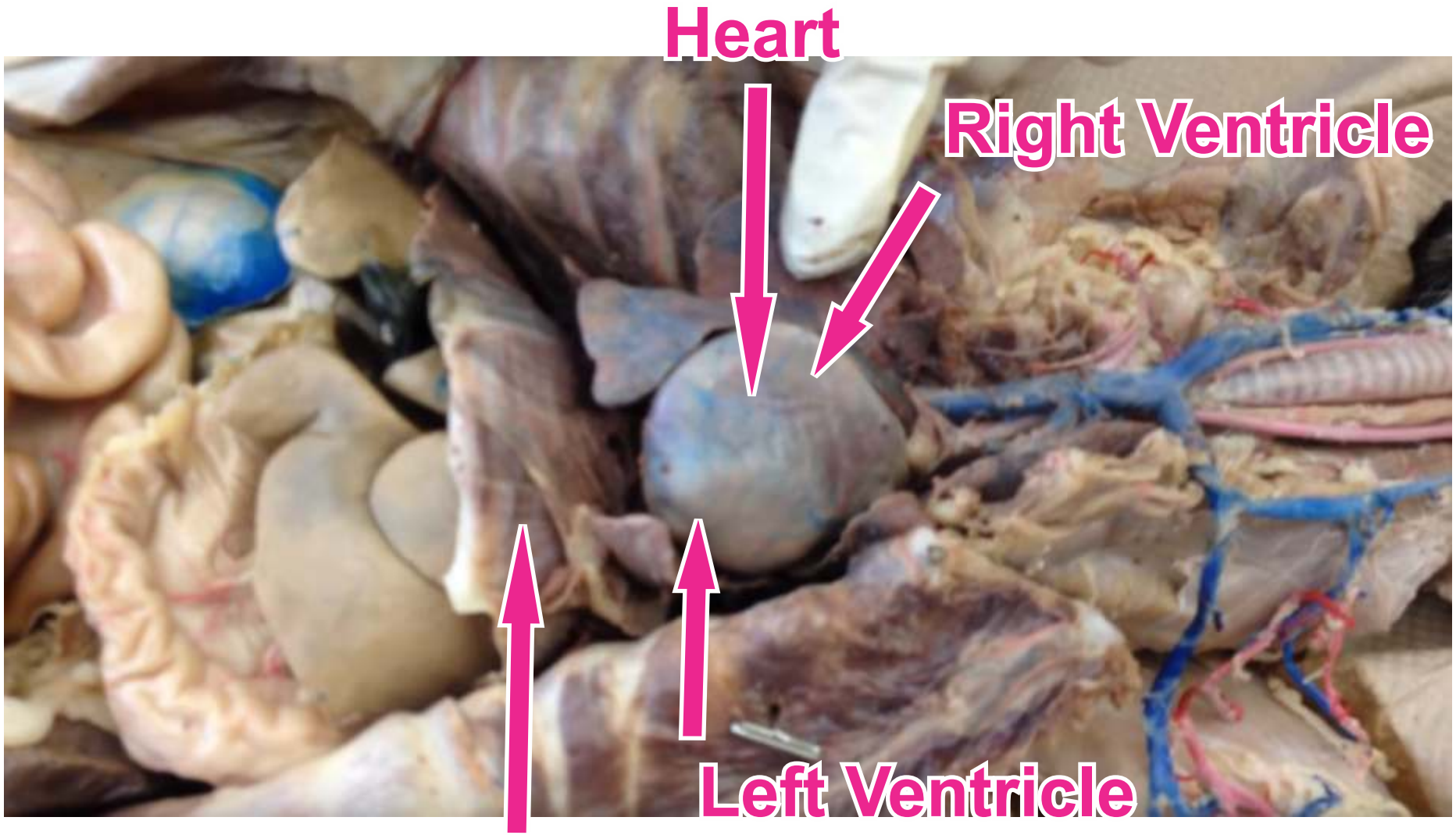
Heart
Right Ventricle
Left Ventricle
Diaphragm

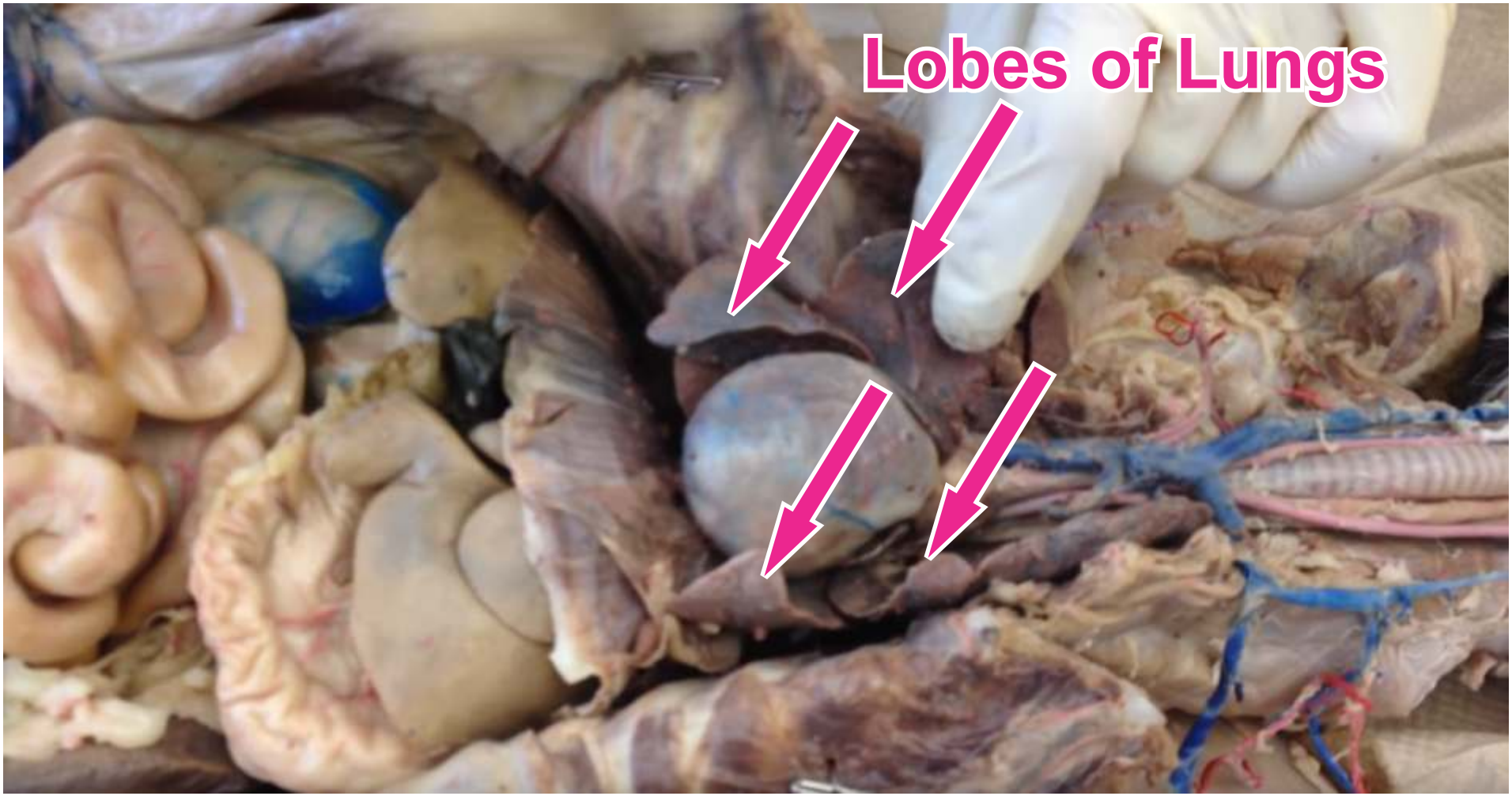
Lobes of Lungs

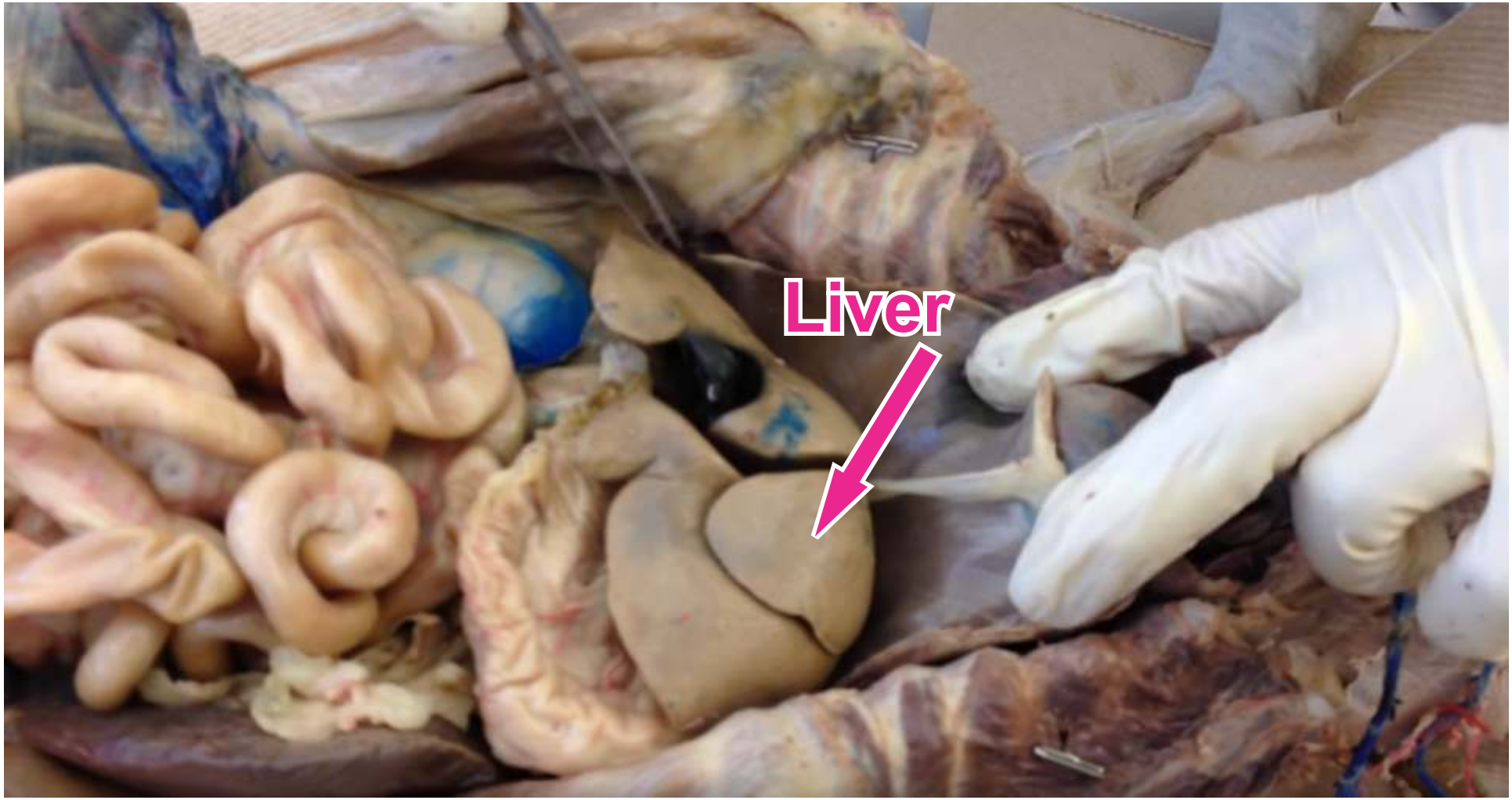
Liver

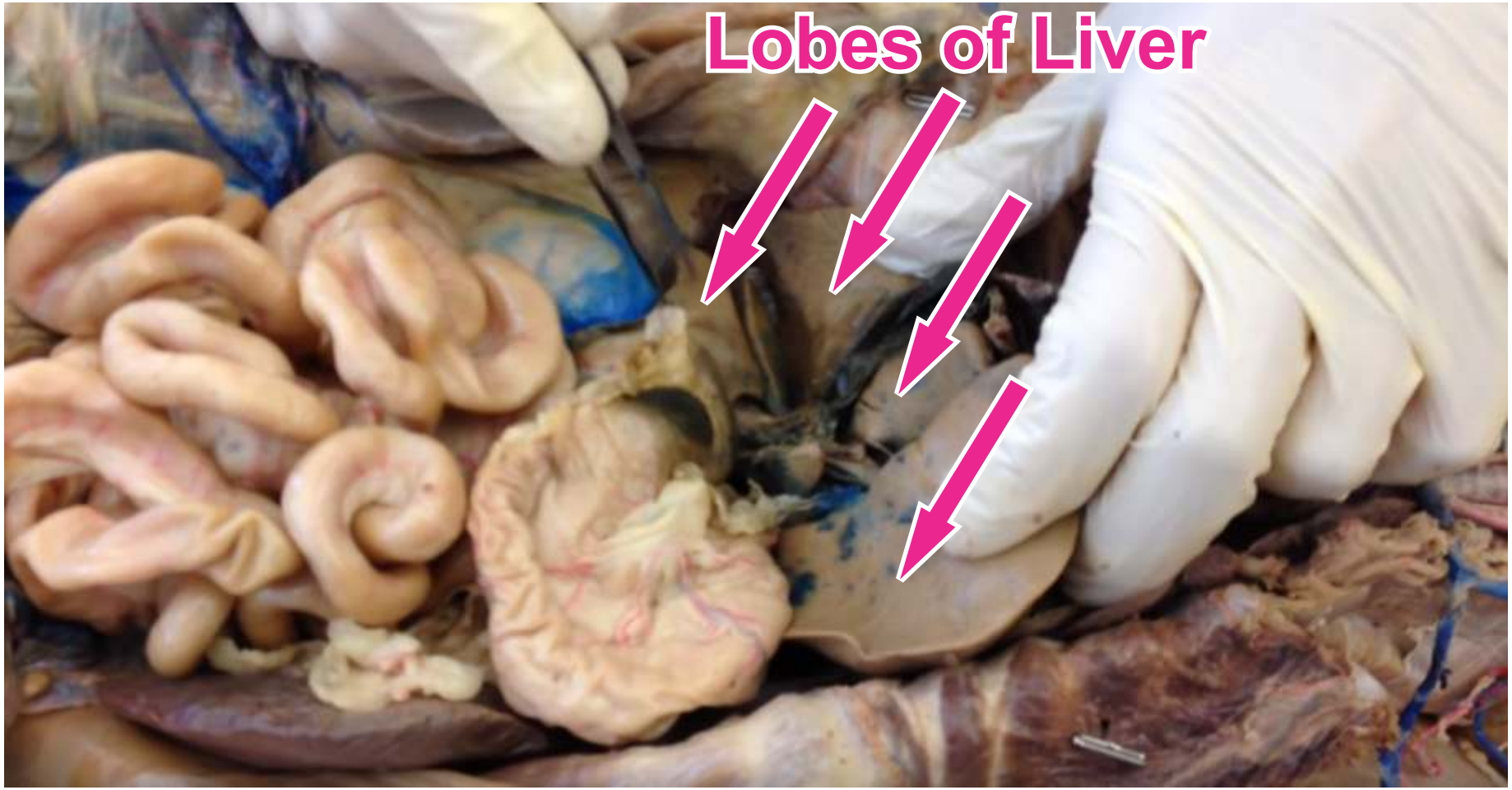
Lobes of Liver

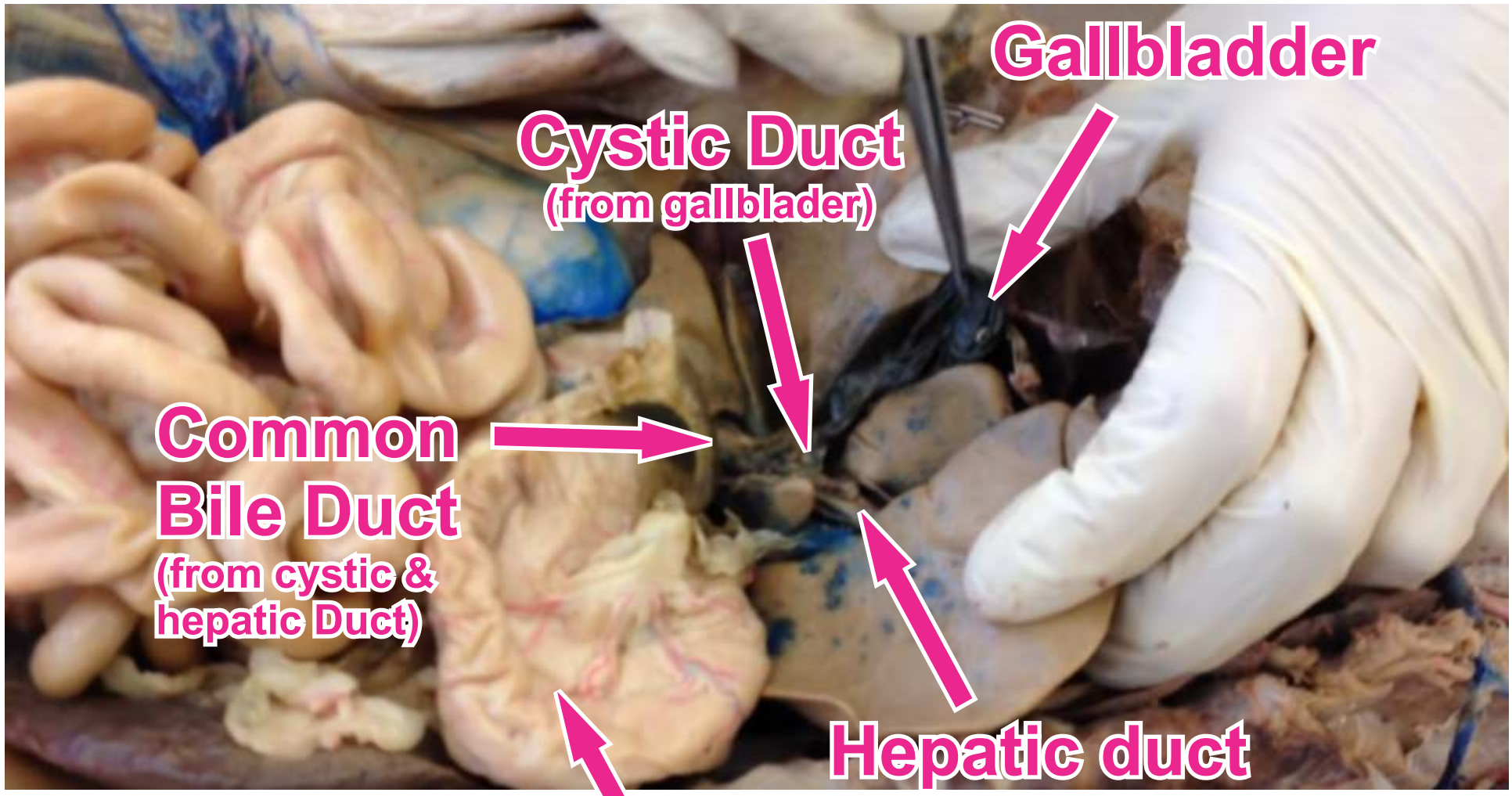
Gallbladder
Cystic Duct
(from gallblader)
Common
Bile Duct
(from cystic &
hepatic Duct)
Hepatic duct
(from liver)
Stomach

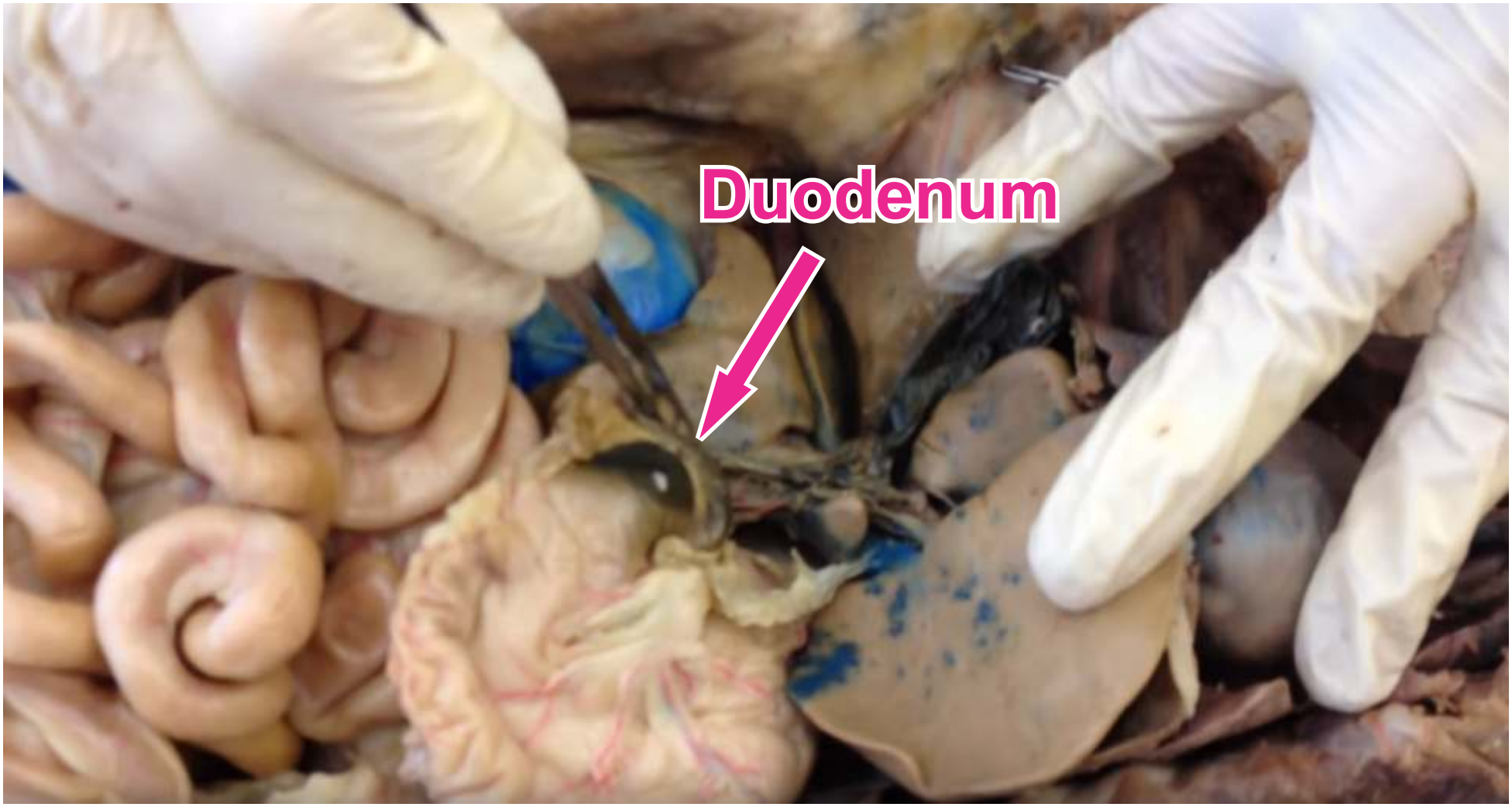
Duodenum

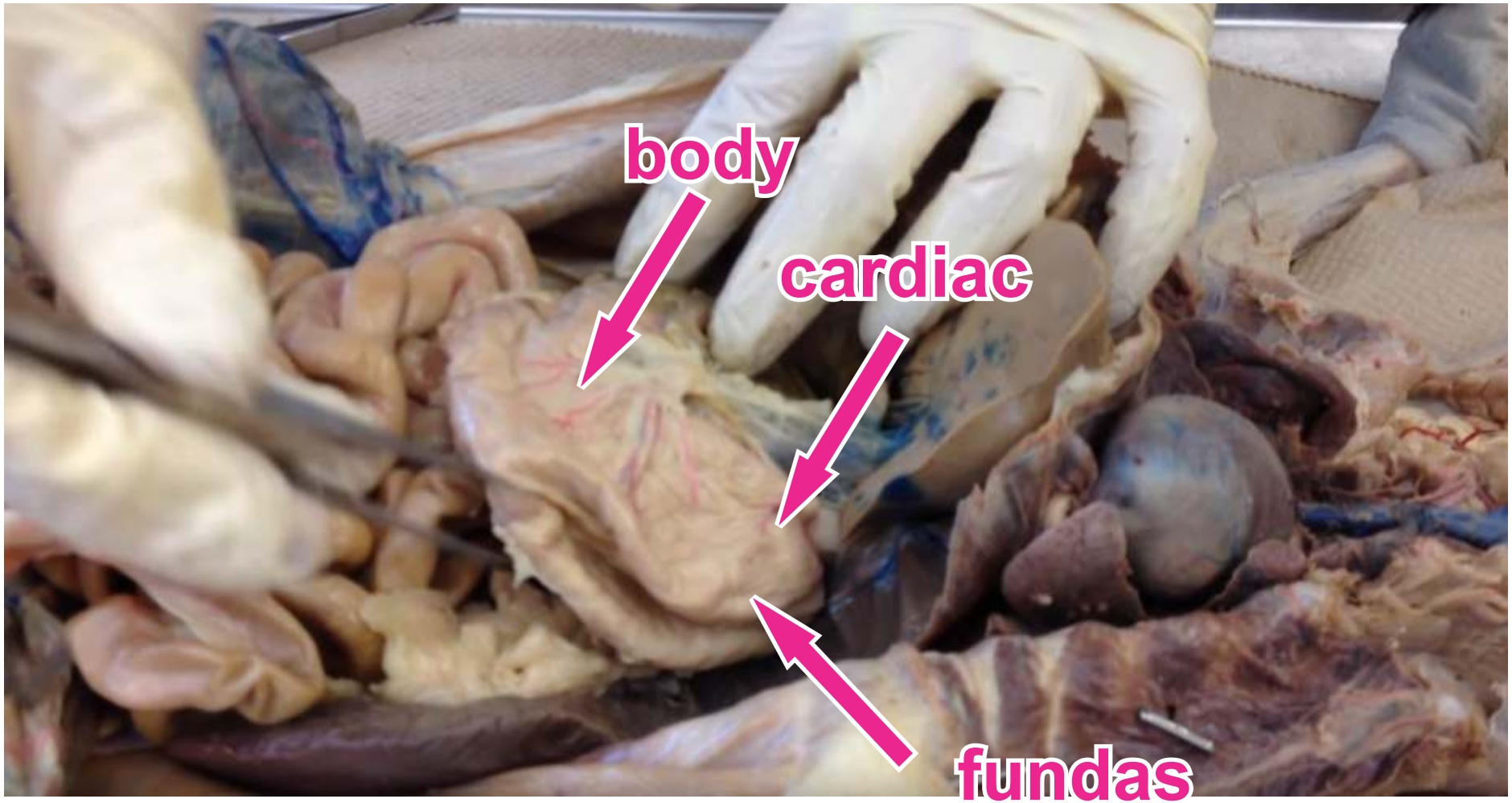
body
cardiac
fundas

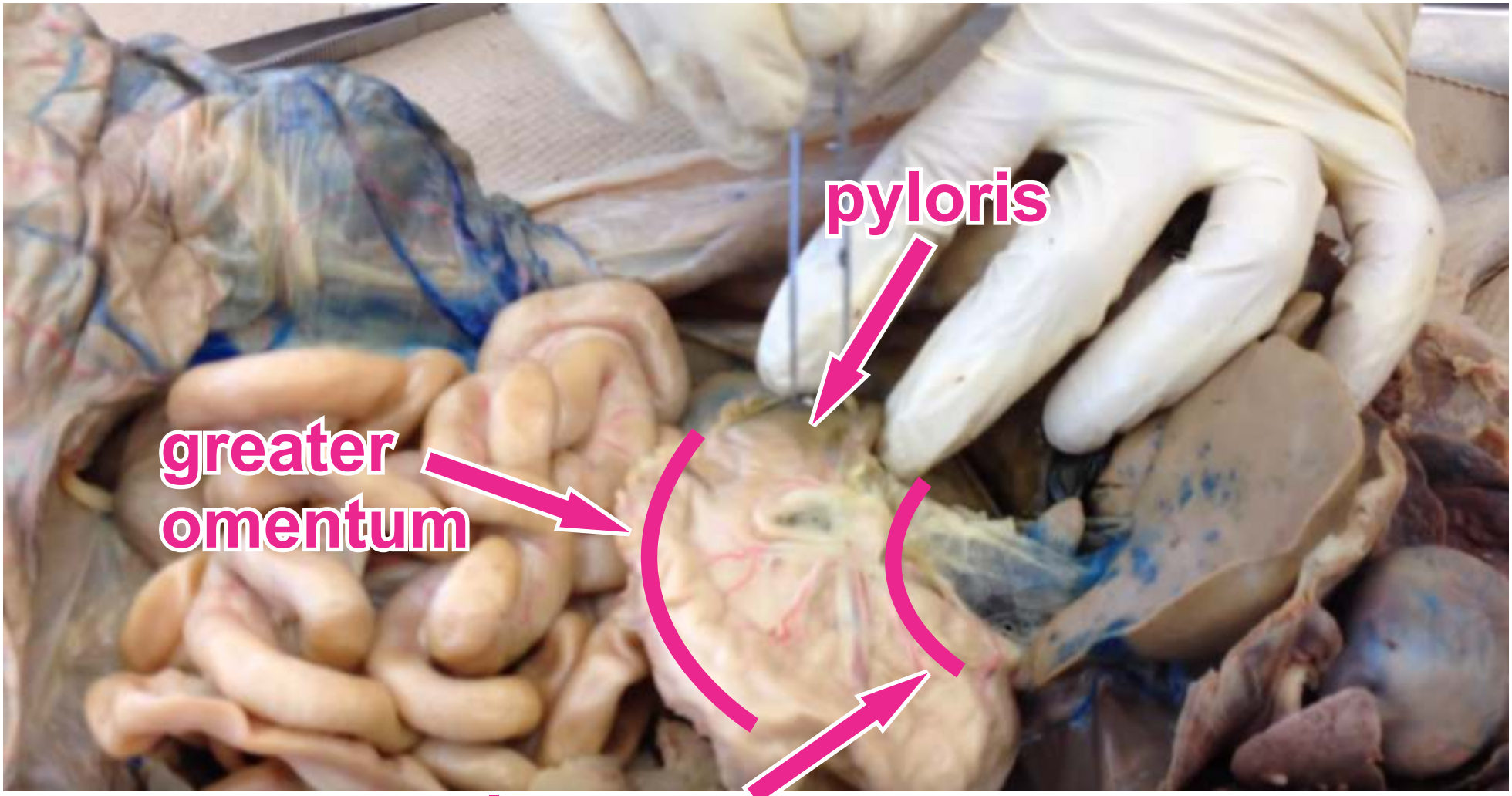
pyloris
greater
omentum
lesser
omentum

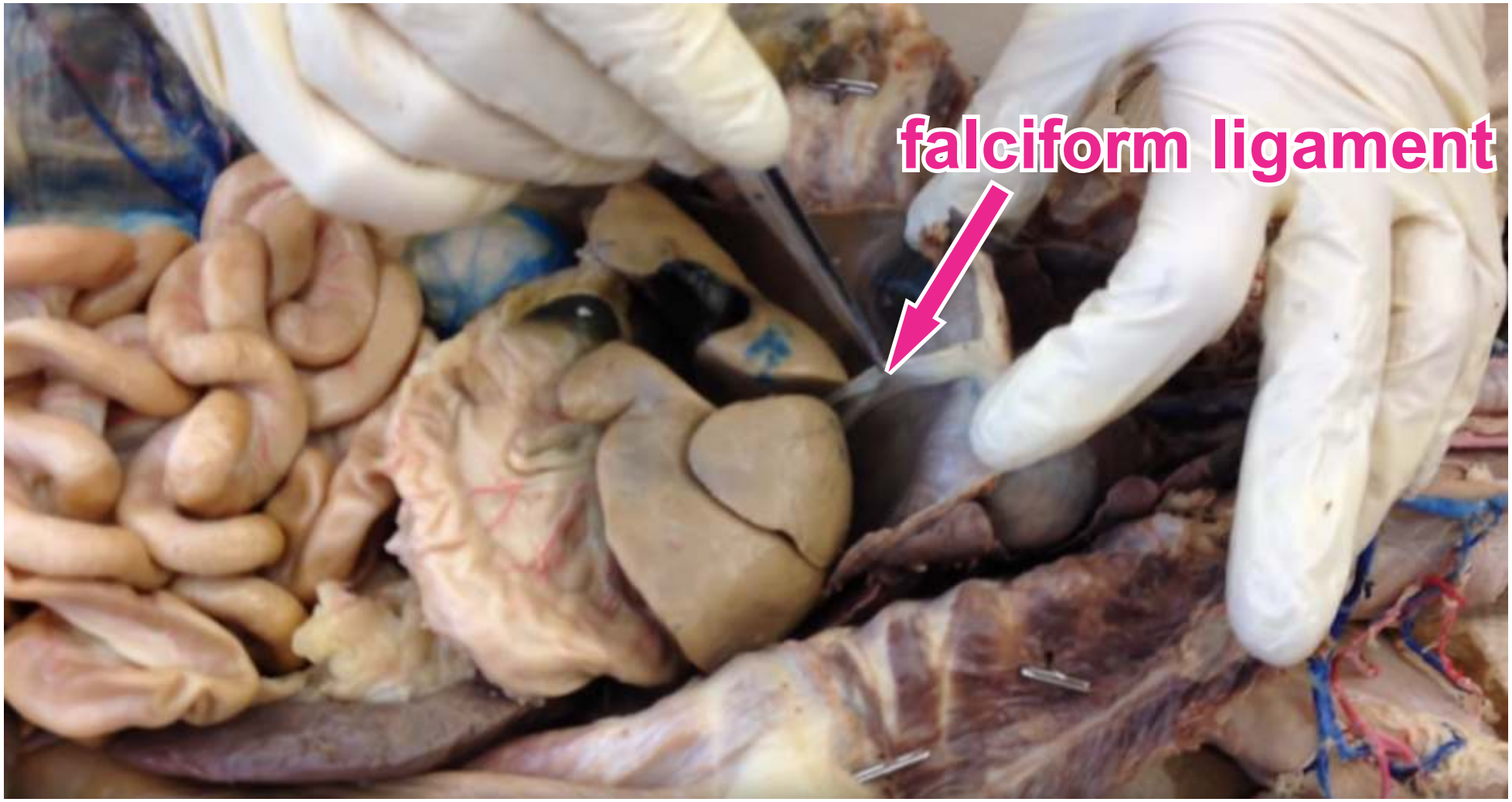
falciform ligament

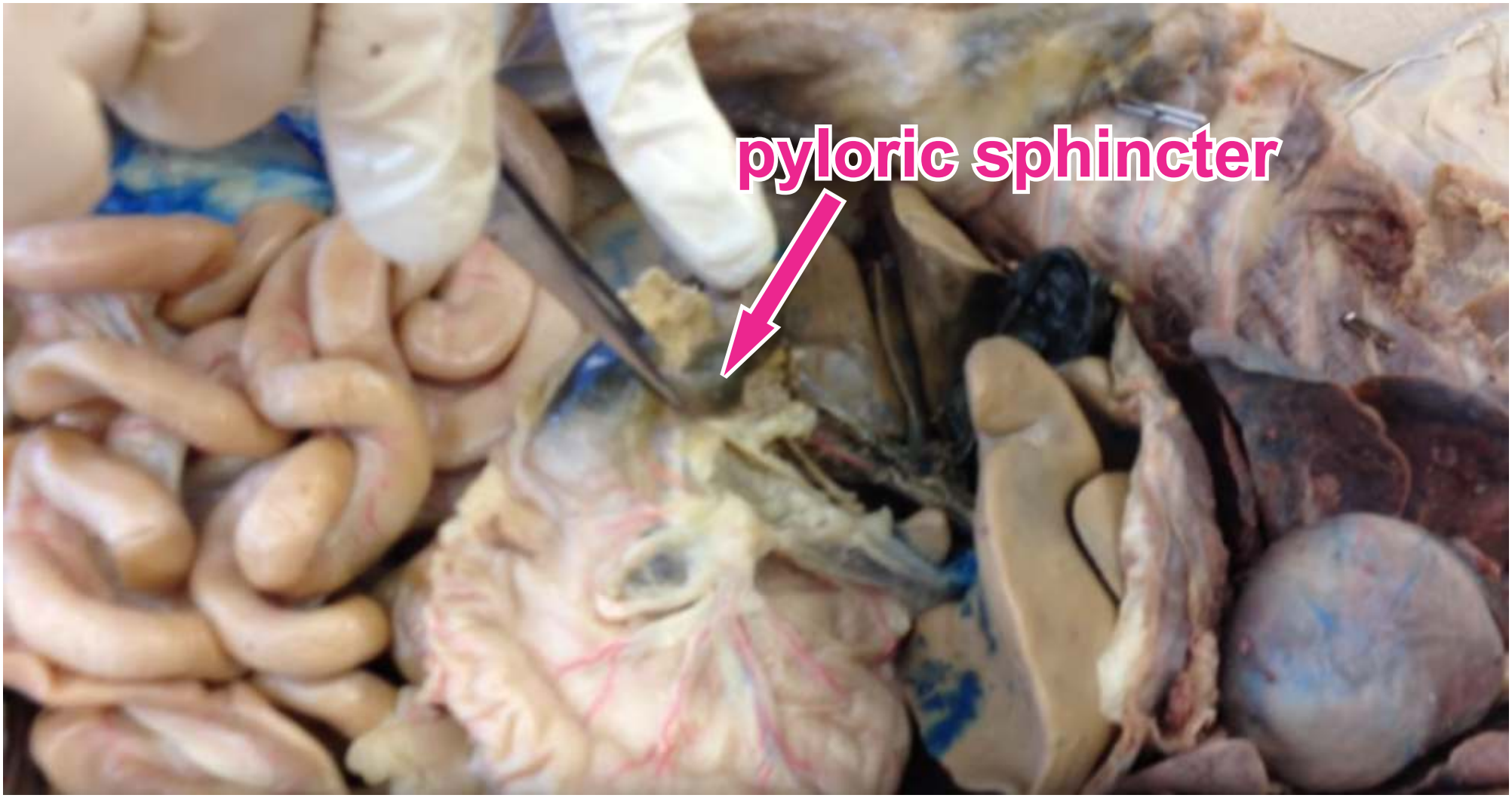
pyloric sphincter

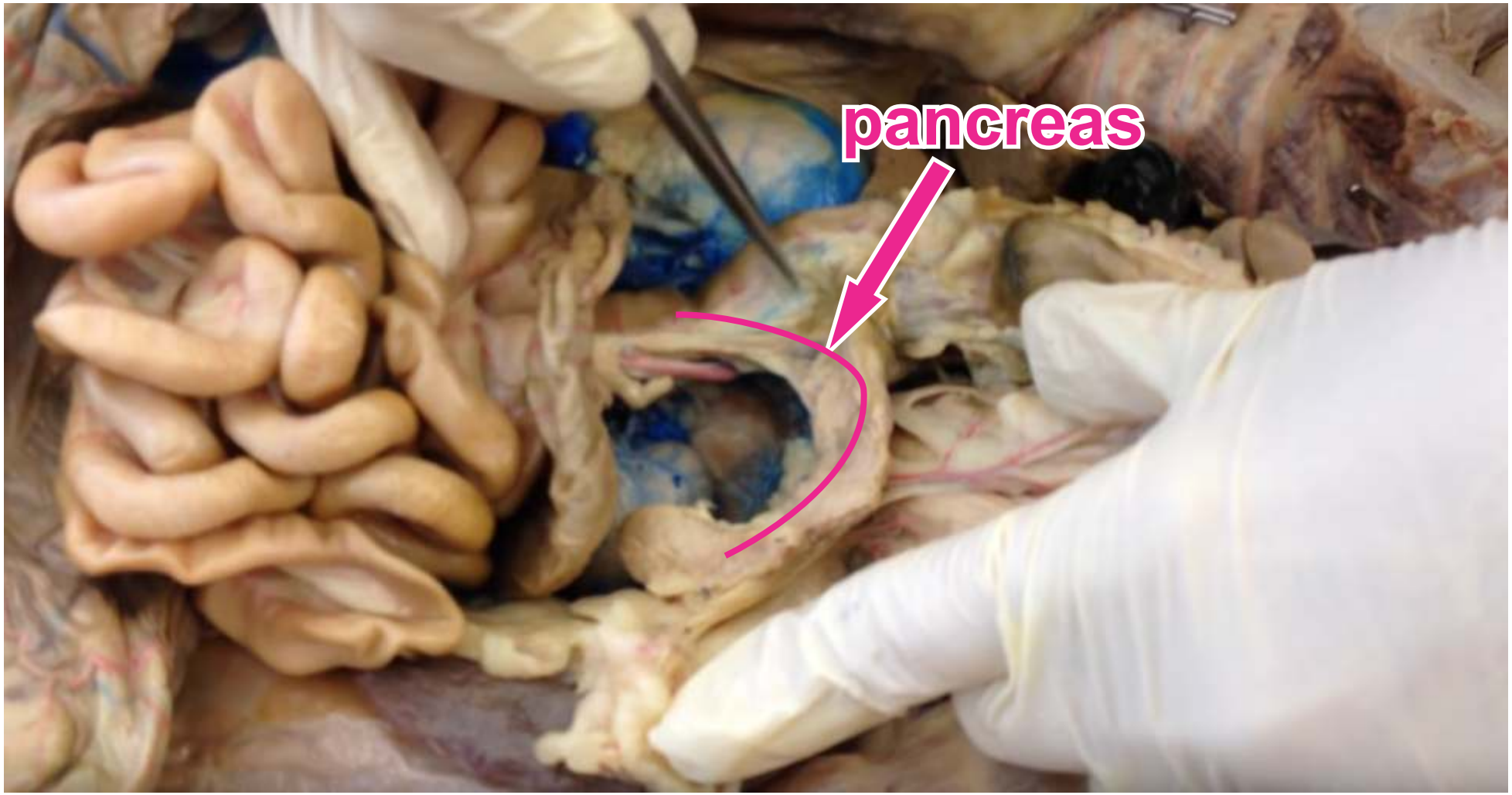
pancreas

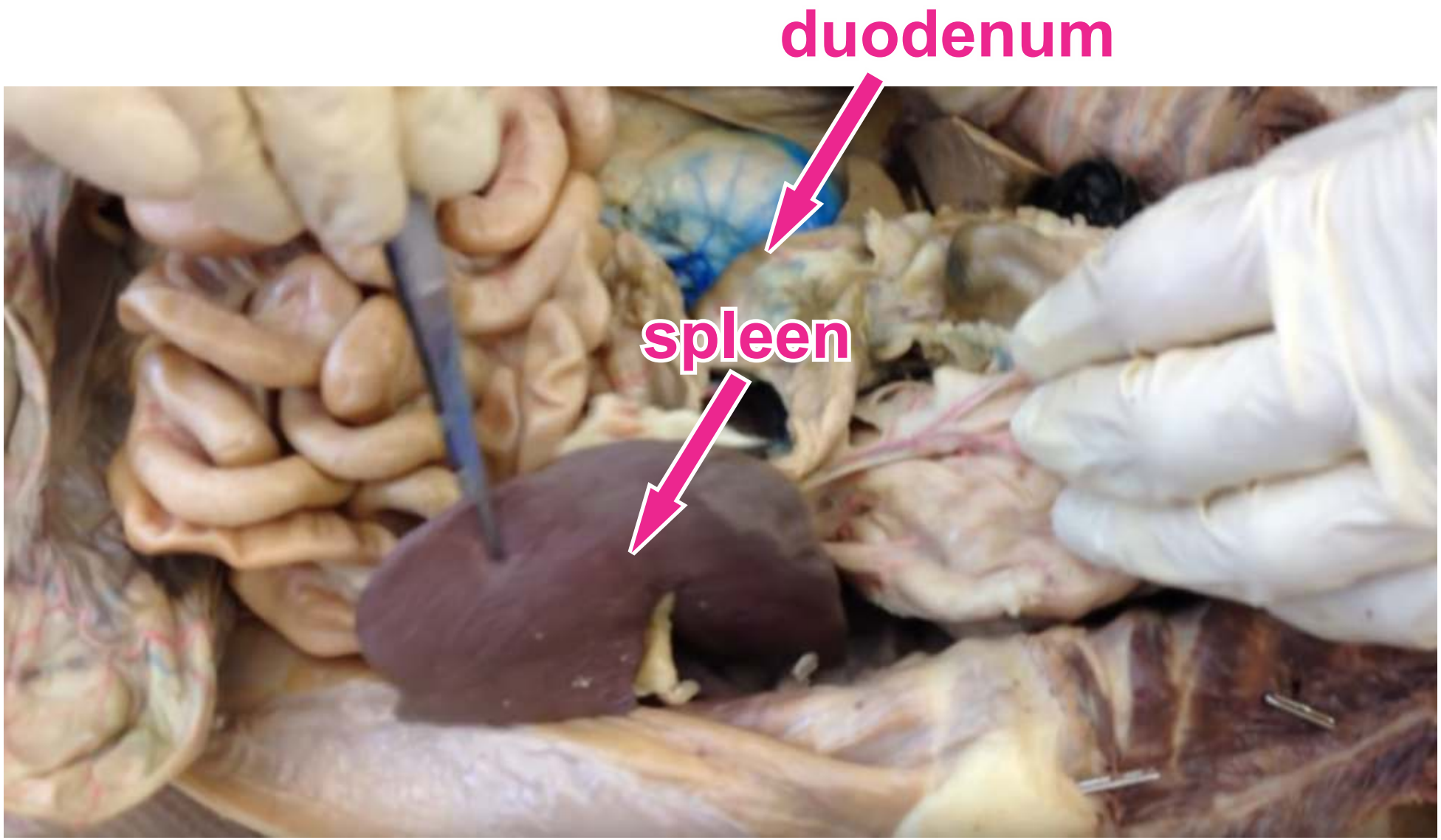
duodenum
spleen

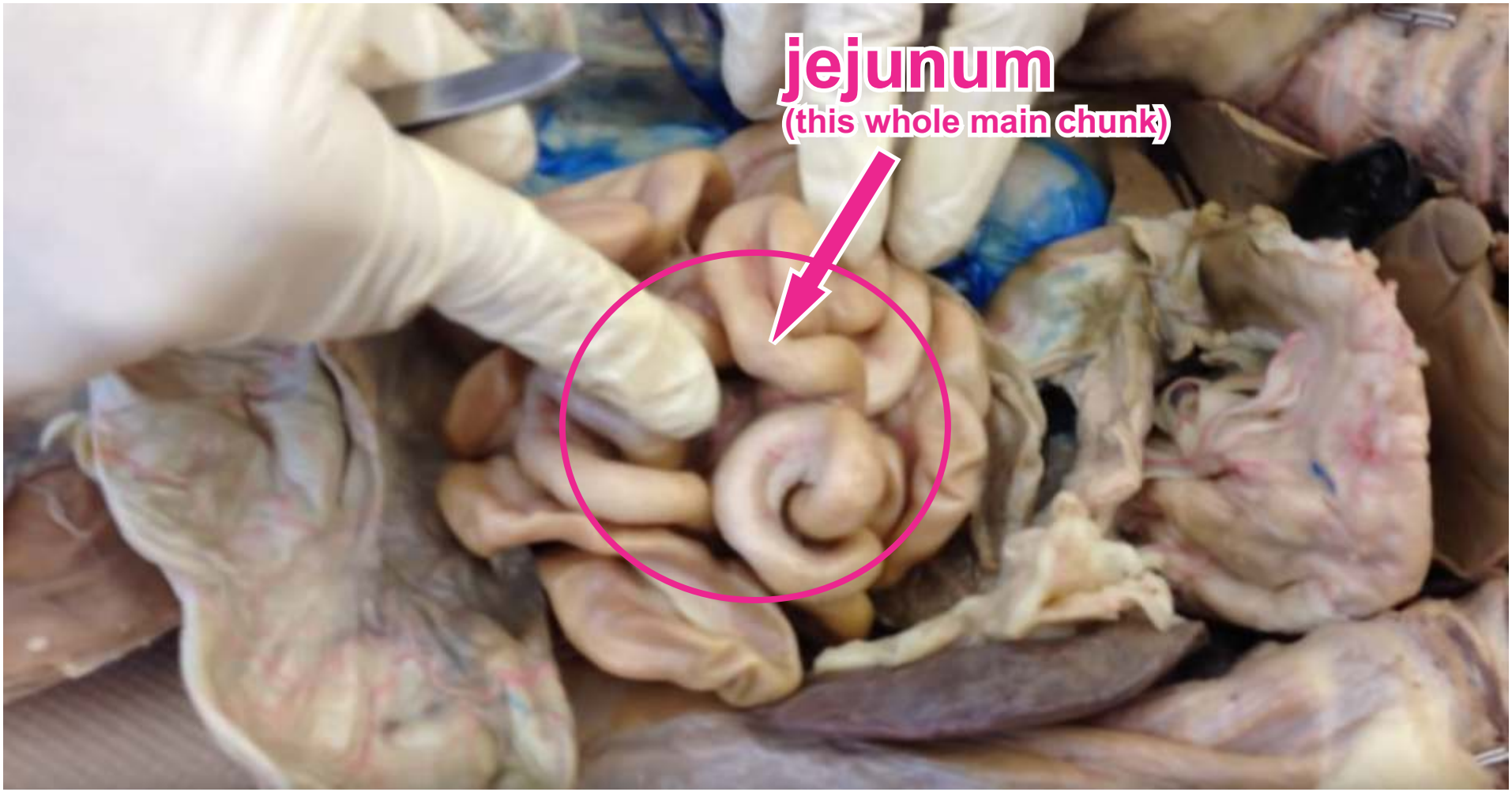
jejunum
(this whole main chunk)

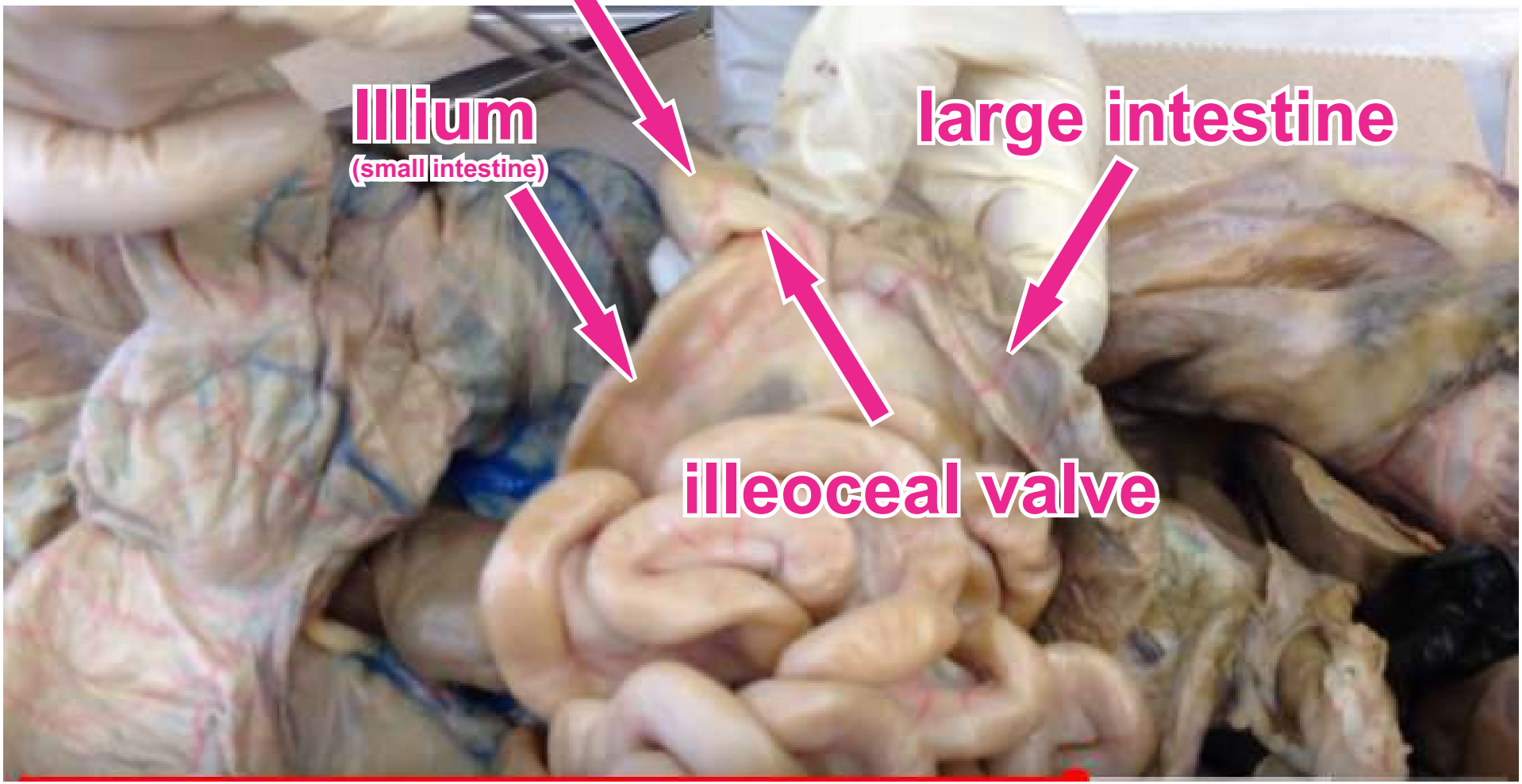
cecum
(of large intestine)
Illium
(small intestine)
large intestine
illeoceal valve

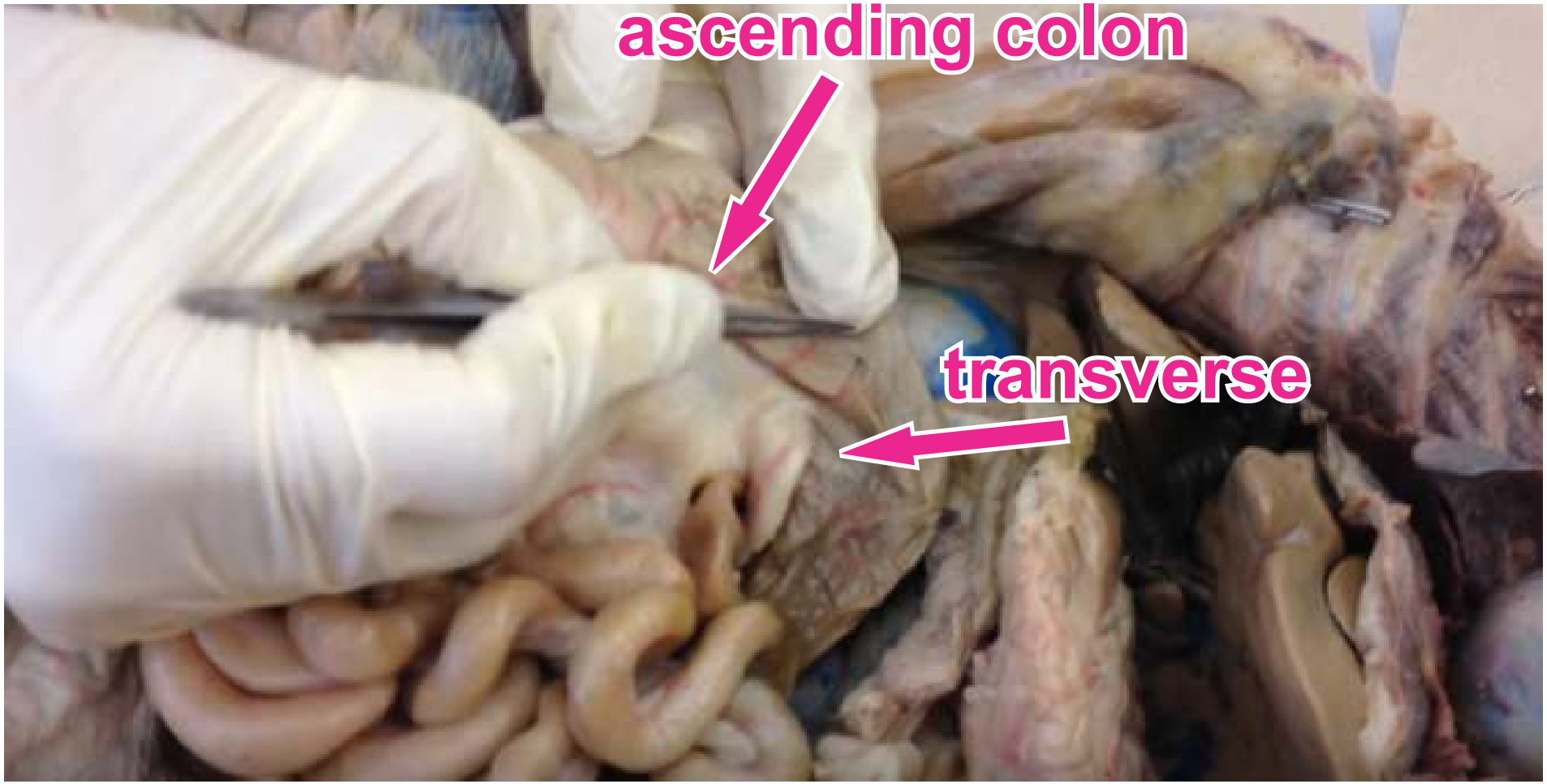
ascending colon
transverse

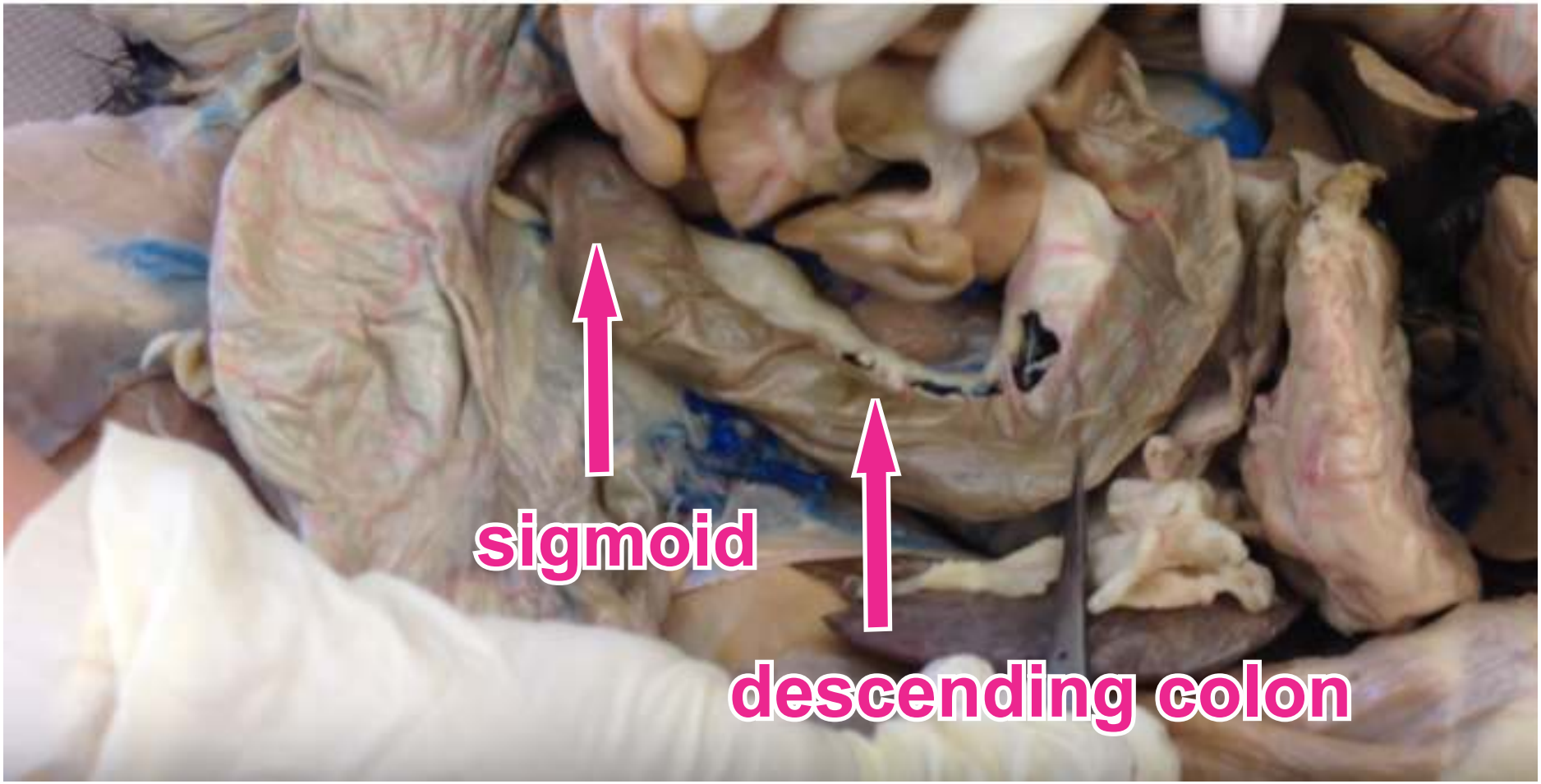
sigmoid
descending colon

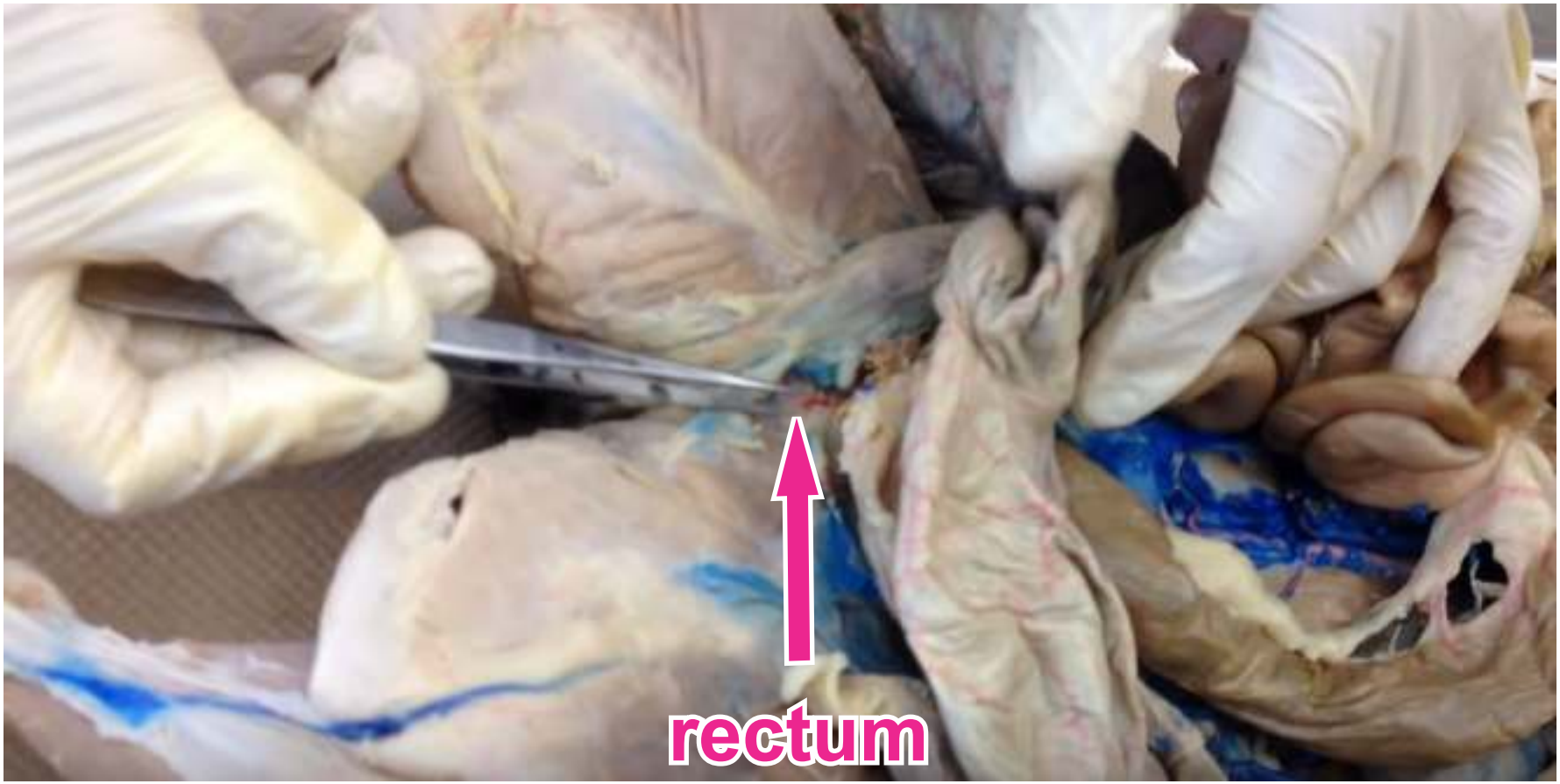
rectum

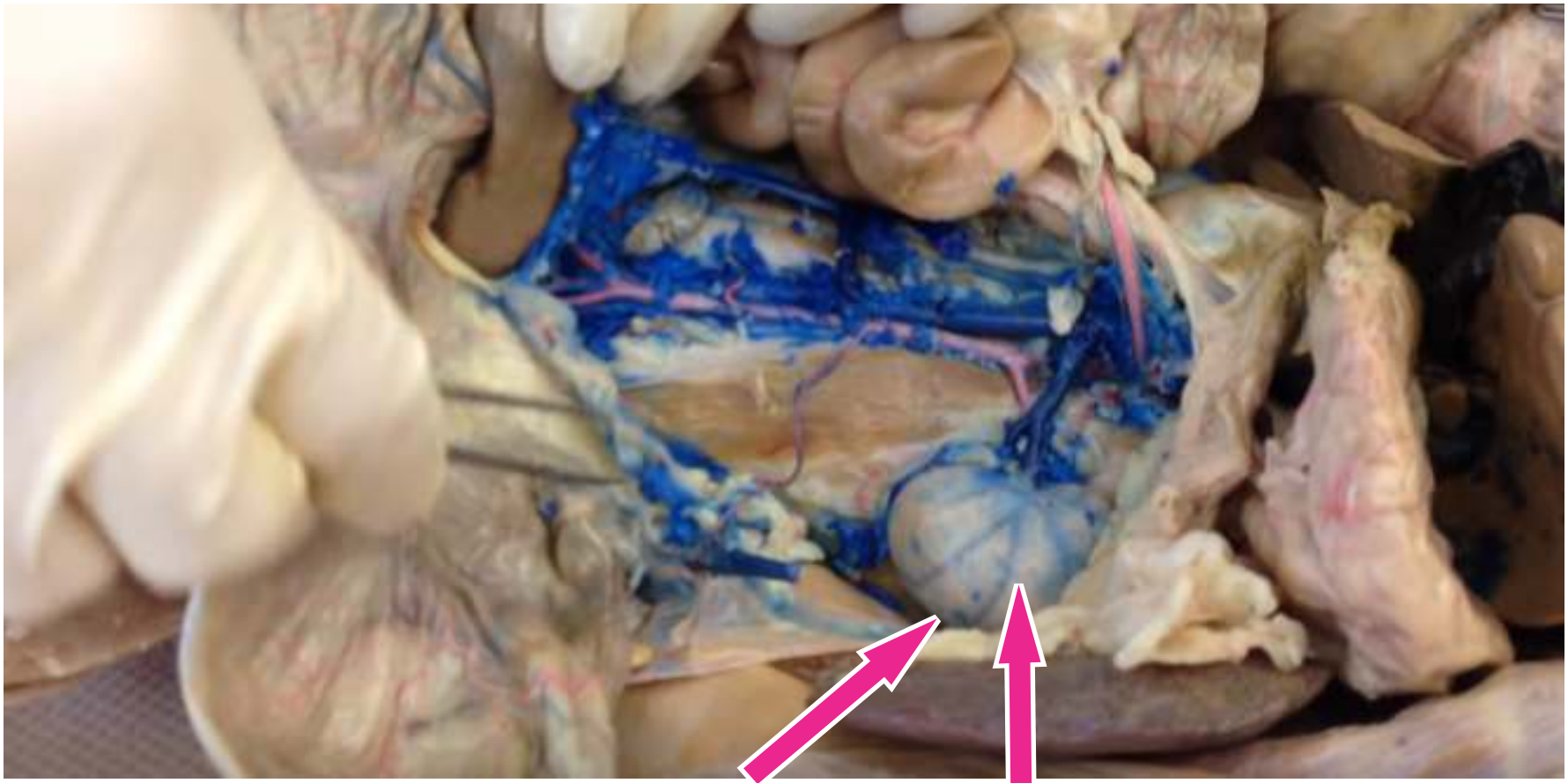
adrenal gland
kidney

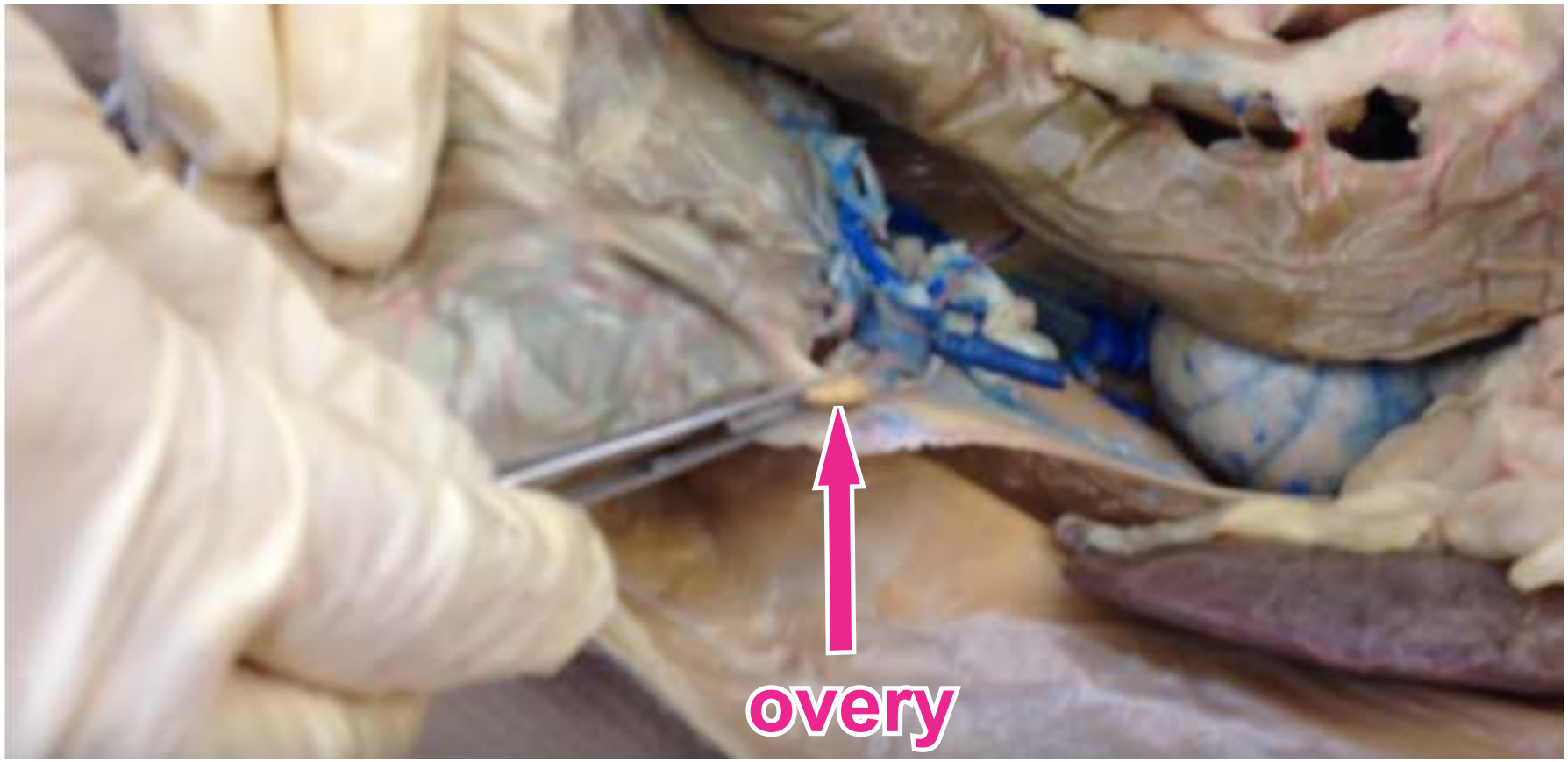
overy

Uterine Horns

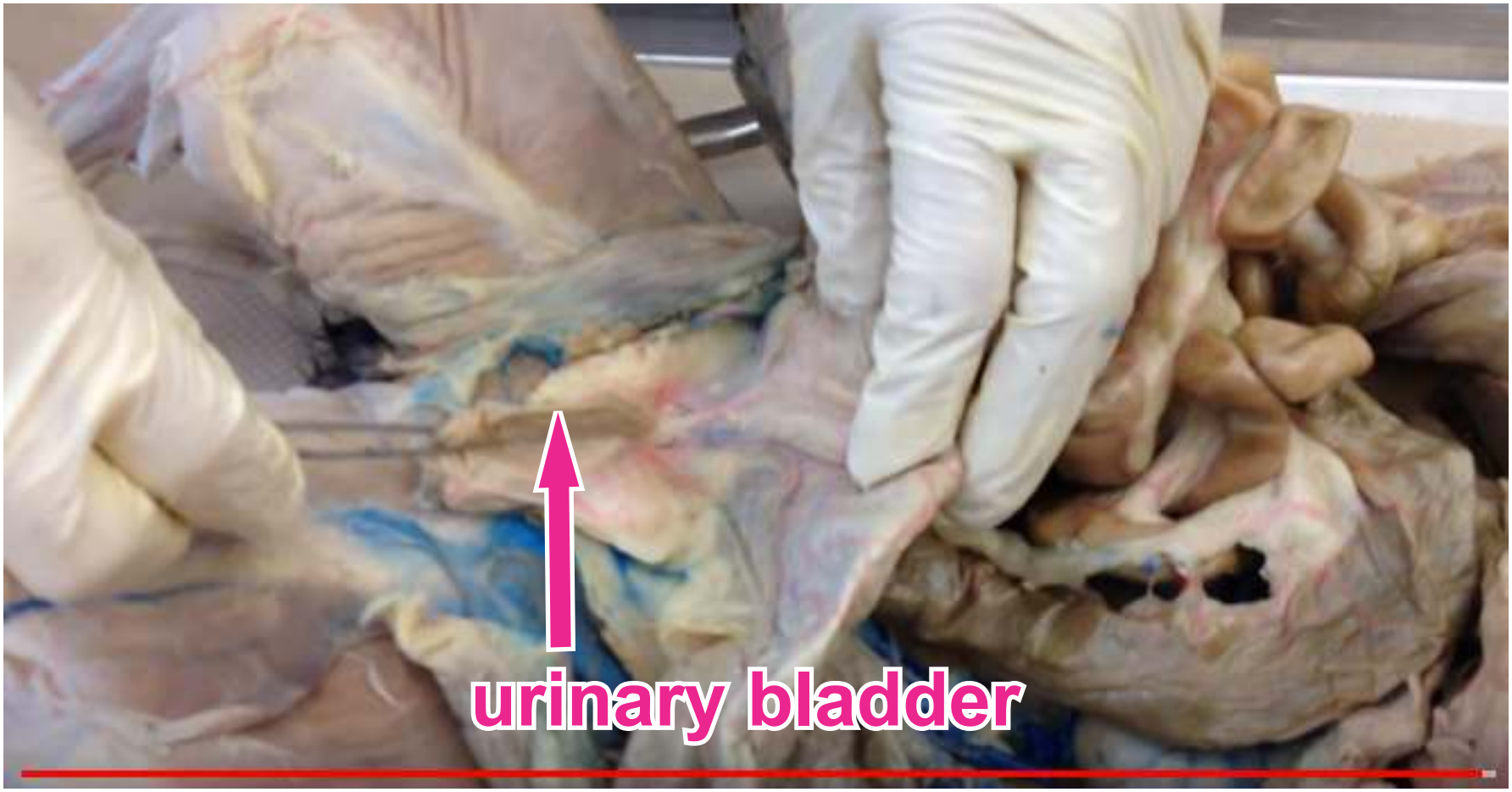
urinary bladder

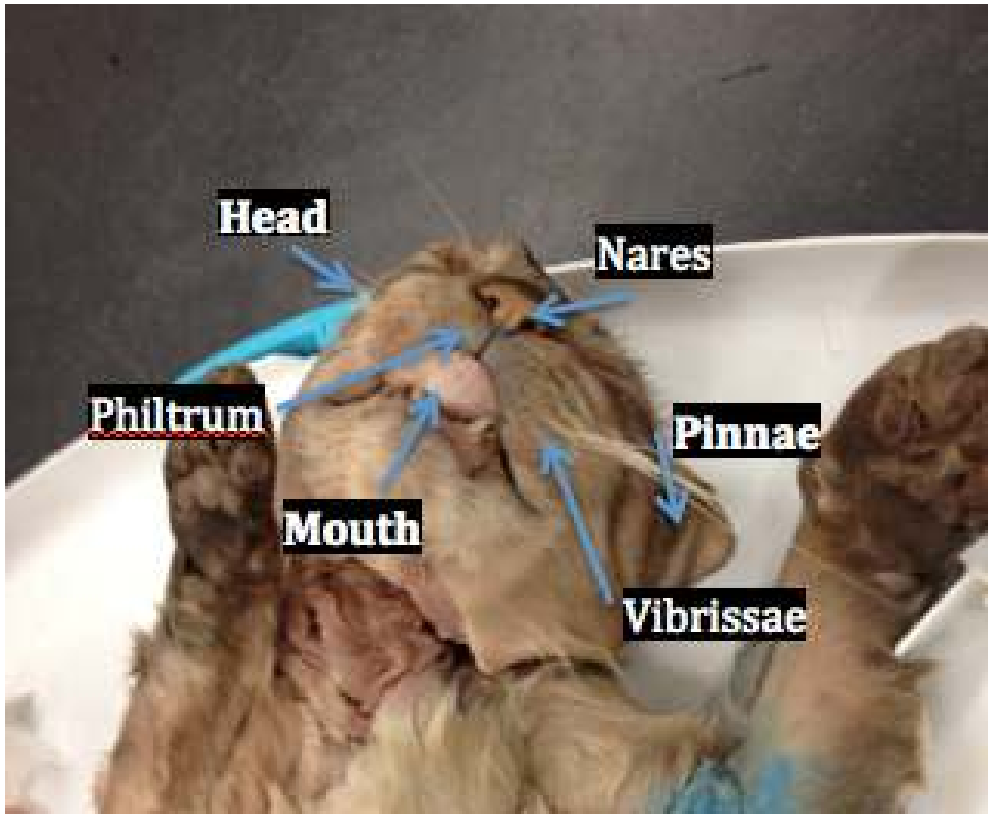
Head
Nares
Philtrum
Pinnae
Mouth
Vibrissae

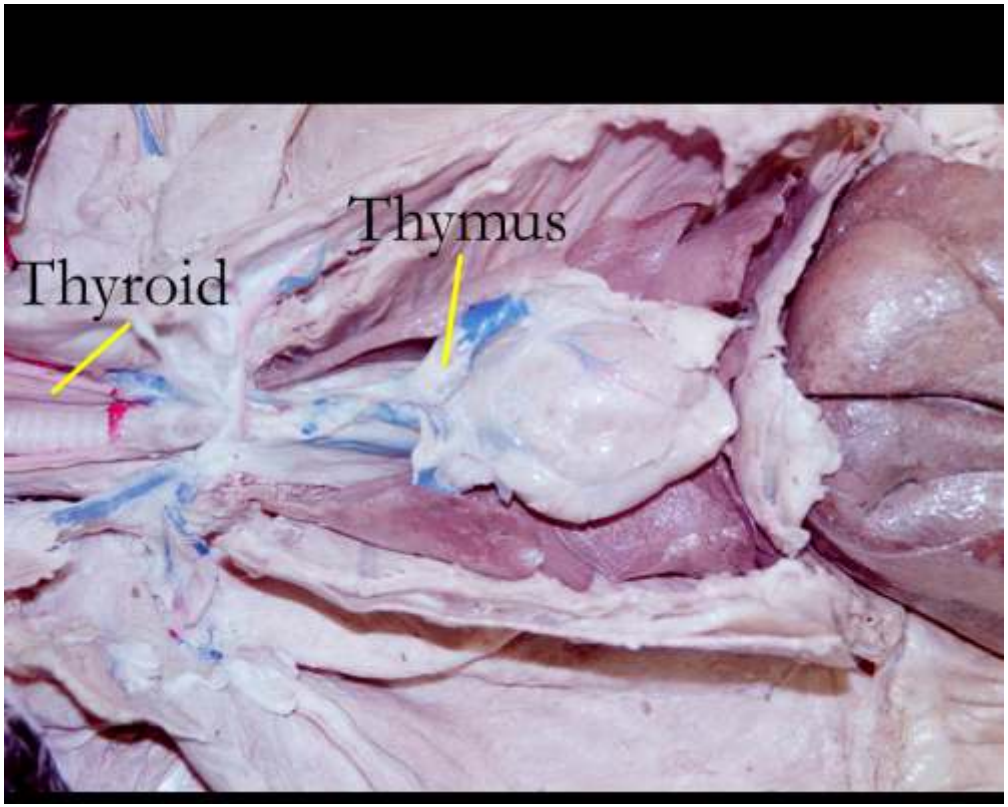
Thyroid
Thymus

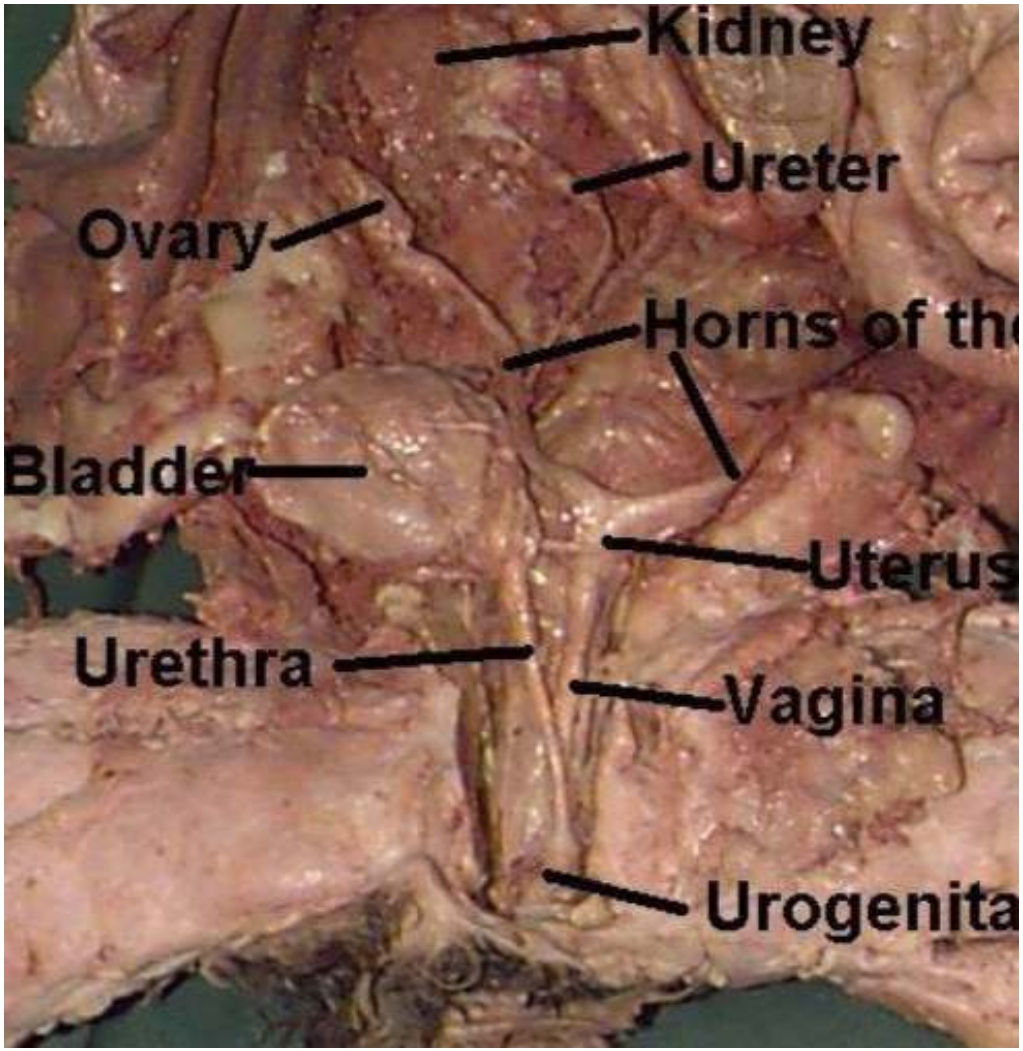
Kidney
Ureter
Ovary
Horns of th
Bladder
Uterus
Urethra
Vagina
Urogenita

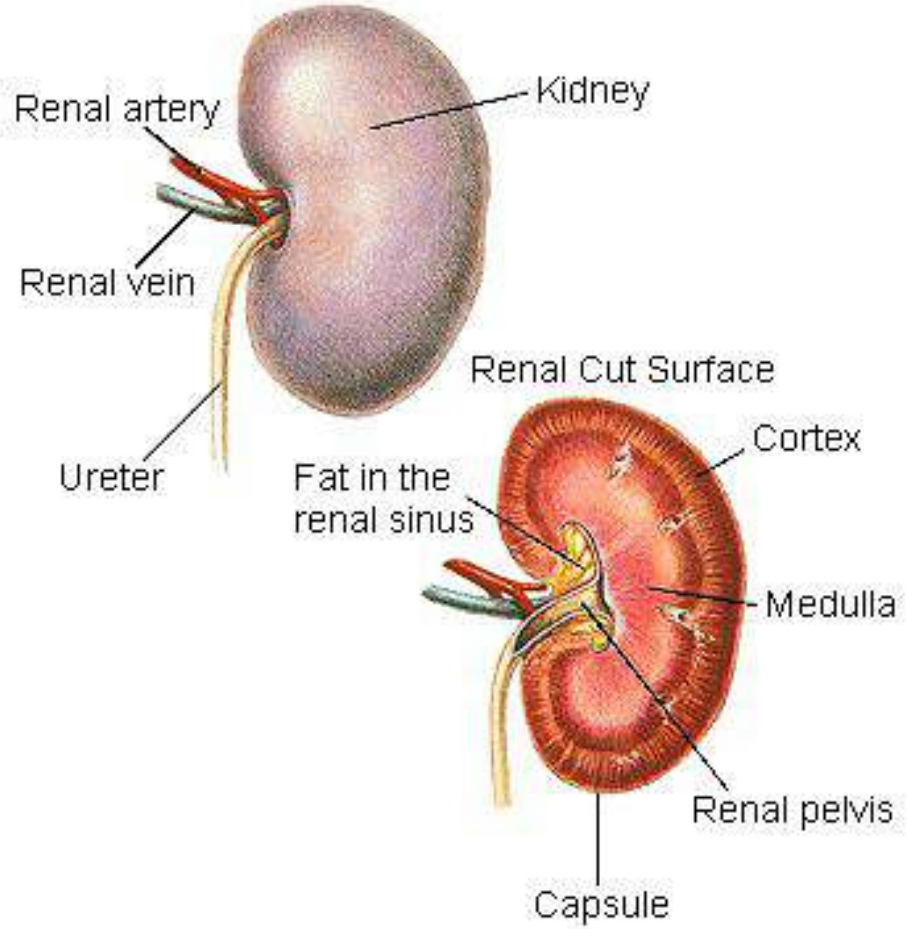
Renal artery
Kidney
Renal vein
Renal Cut Surface
Cortex
Ureter
Fat in the
renal sinus
Medulla
Renal pelvis
Capsule

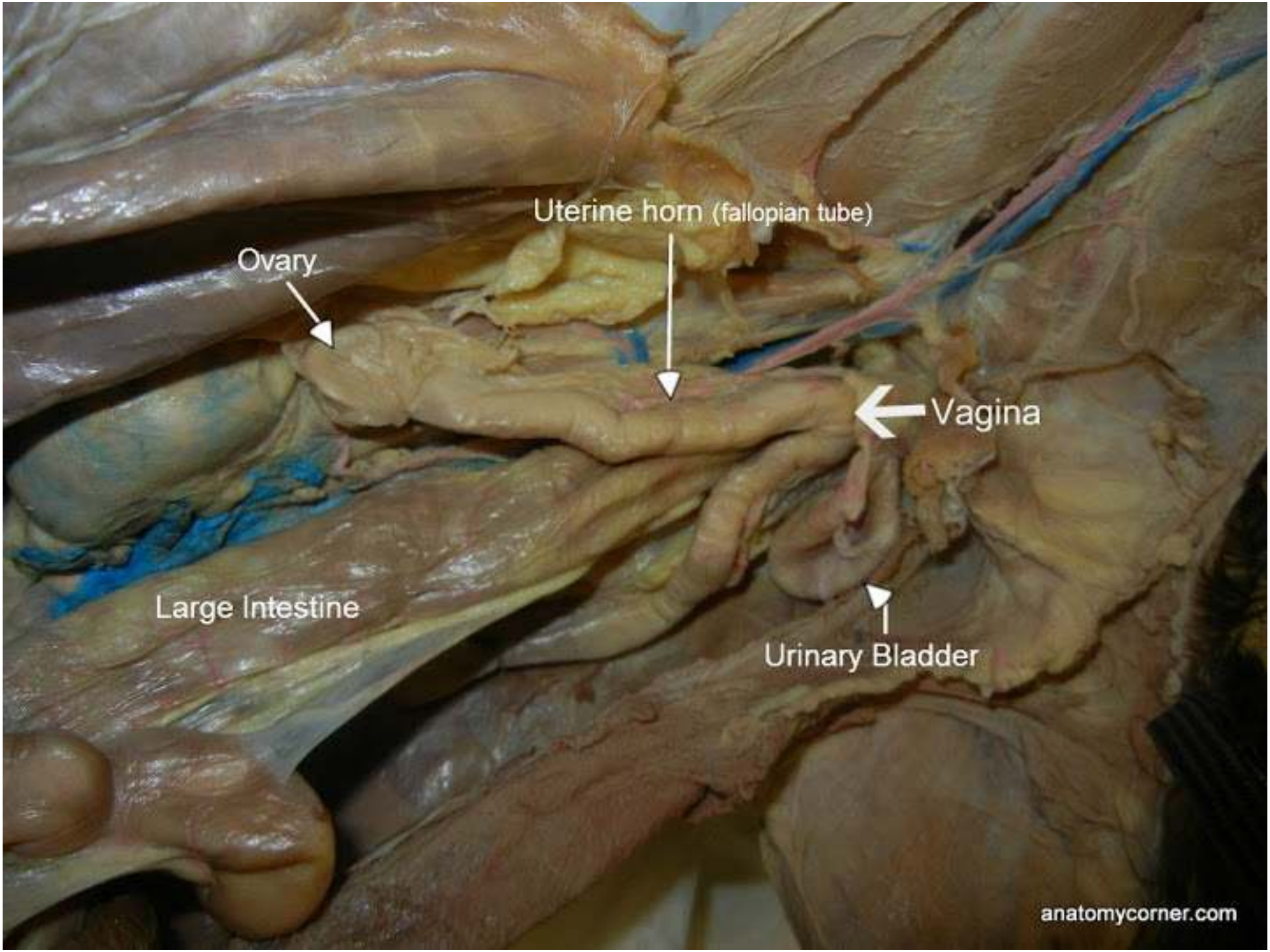
Uterine horn (fallopian tube)
Ovary
Vagina
Large Intestine
Urinary Bladder
anatomycorner.com

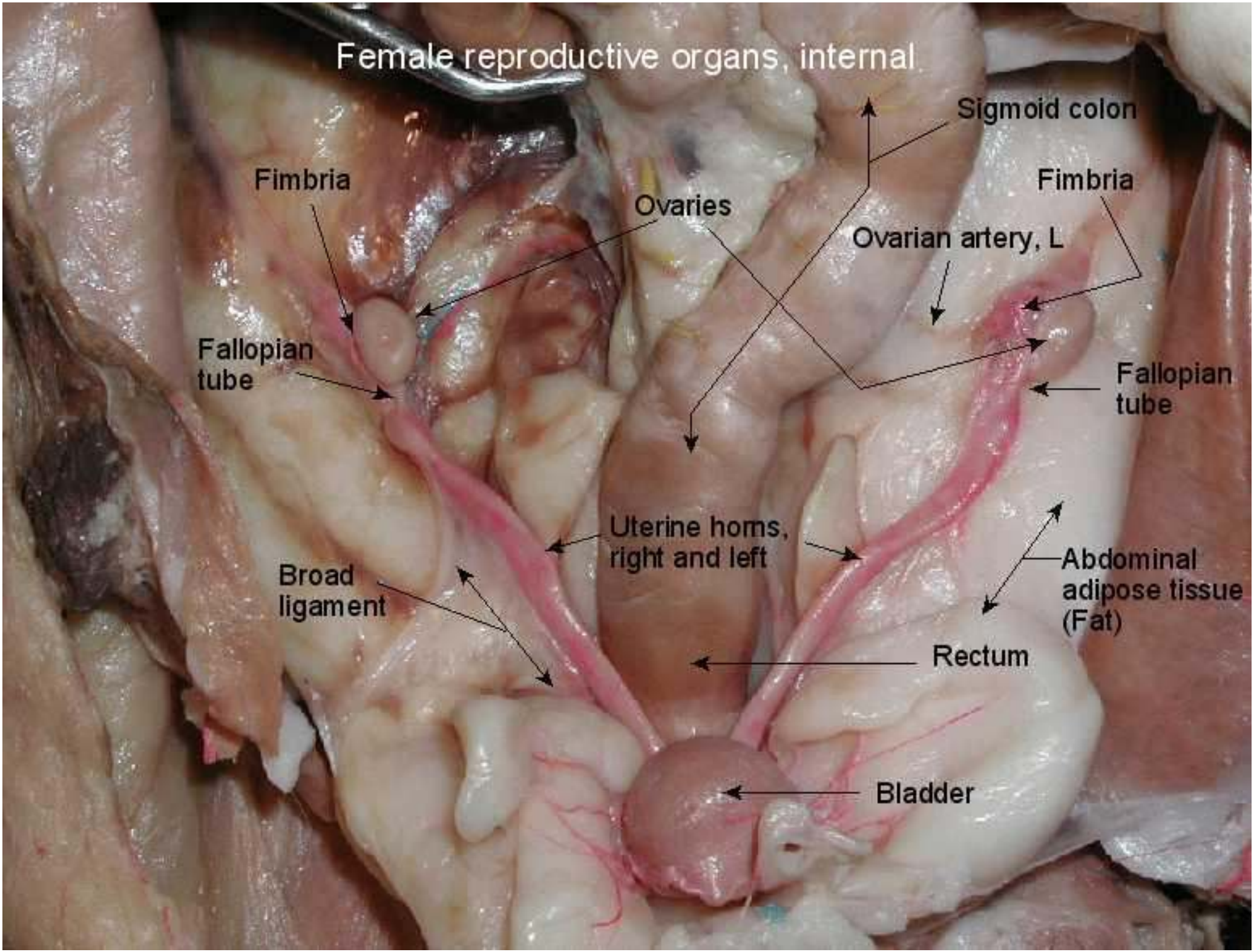
Female reproductive organs, internal
Sigmoid colon
Fimbria
Ovaries
Fimbria
Ovarian artery, L
Fallopian tube
Fallopian tube
Uterine horns, right and left
Broad ligament
Abdominal adipose tissue (Fat)
Rectum
Bladder

Male reproductive system

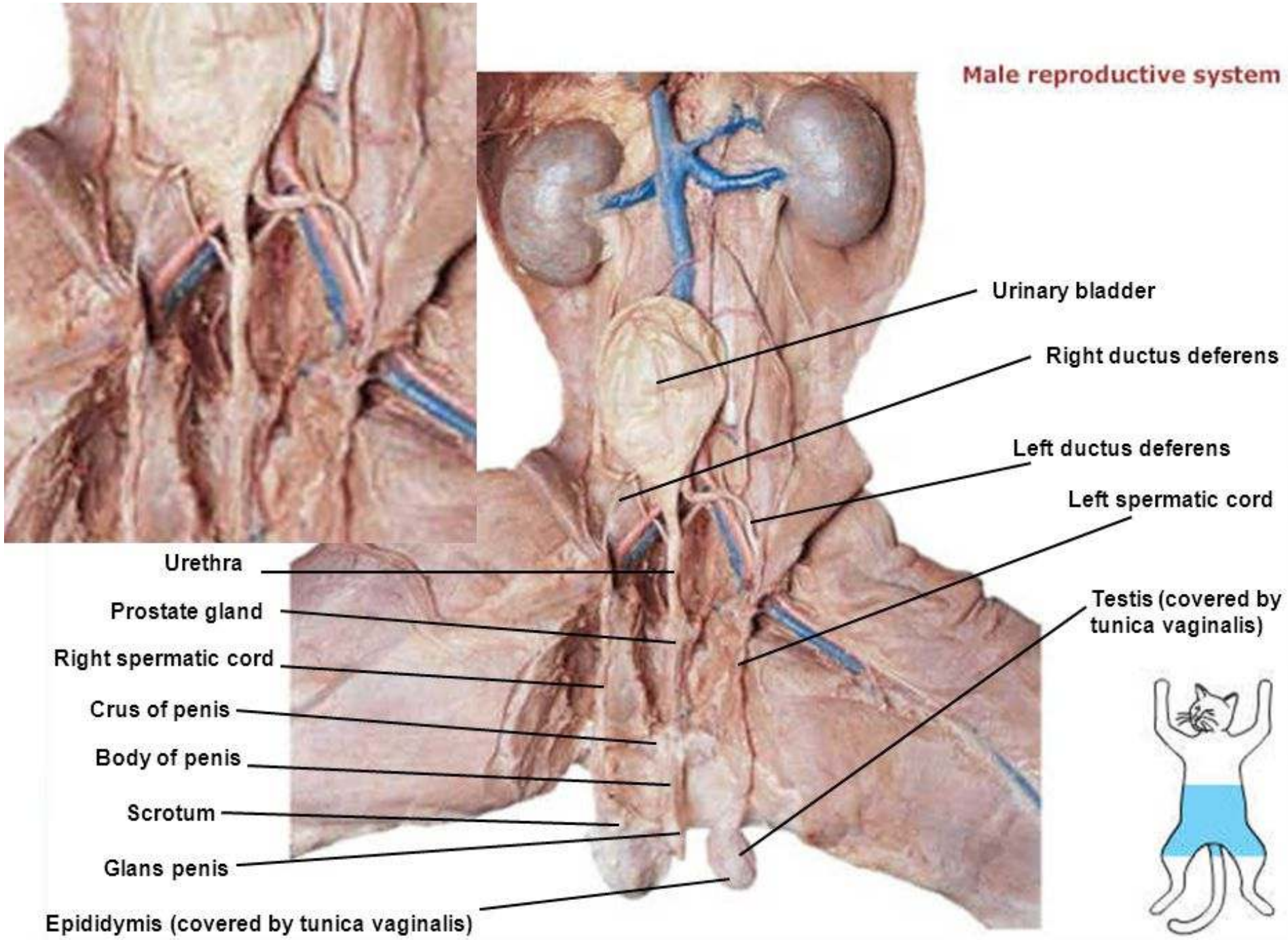

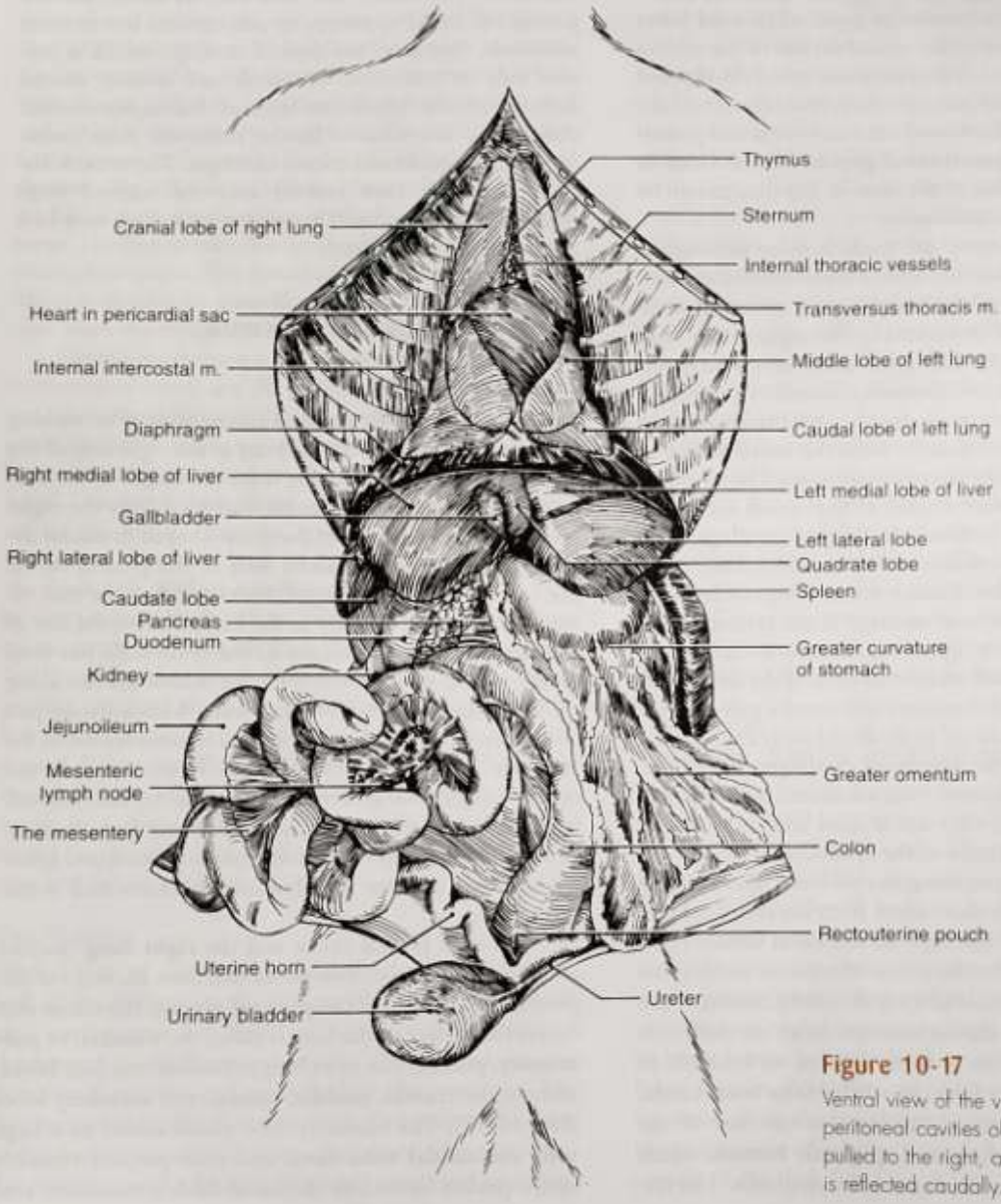

Figure 10-17

Ventral view of the viscera of the pleural and peritoneal cavities of a cat. The intestine is pulled to the right, and the urinary bladder is reflected caudally.

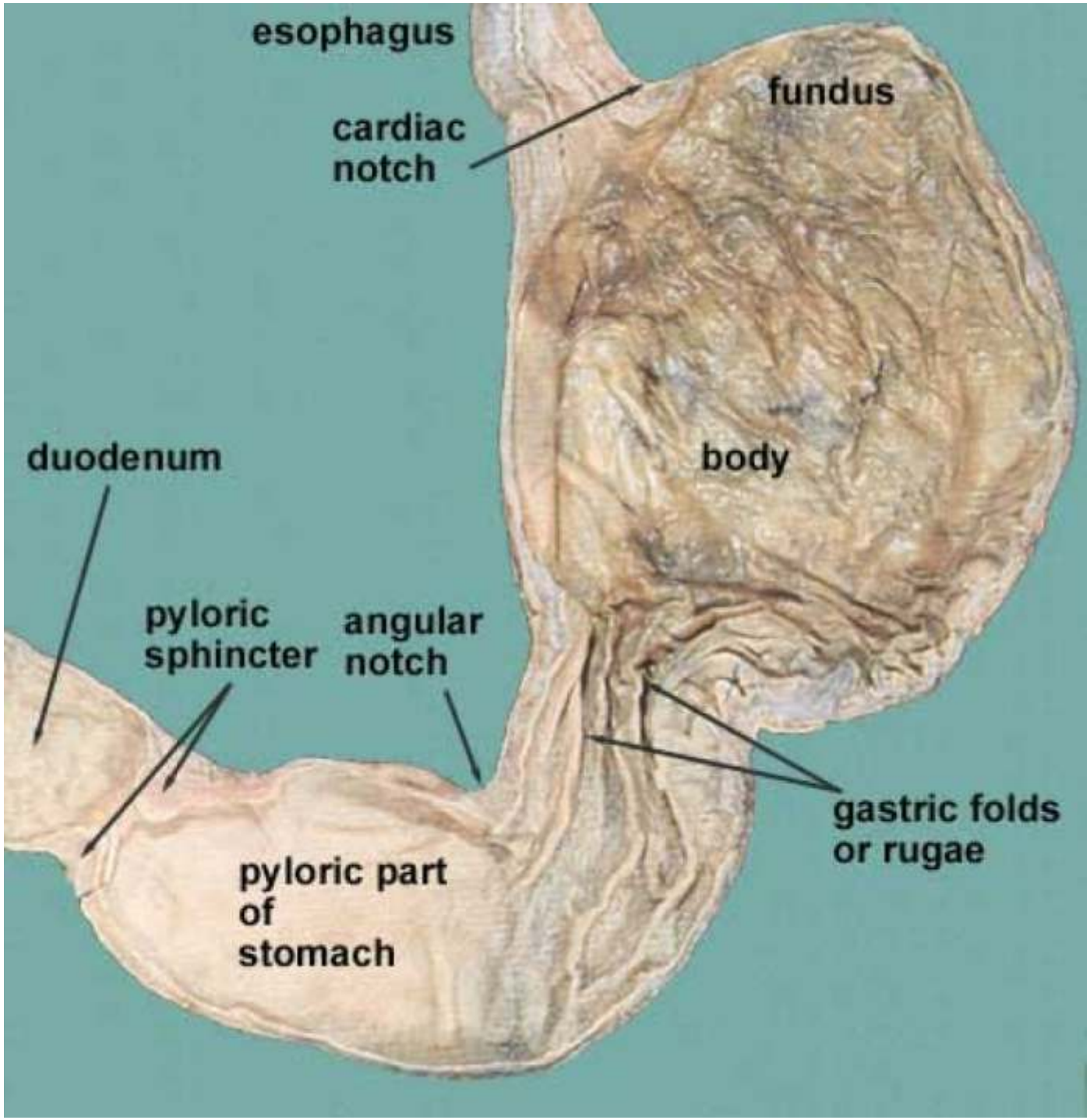
esophagus
fundus
cardiac notch
duodenum
body
pyloric sphincter
angular notch
gastric folds or rugae
pyloric part of stomach

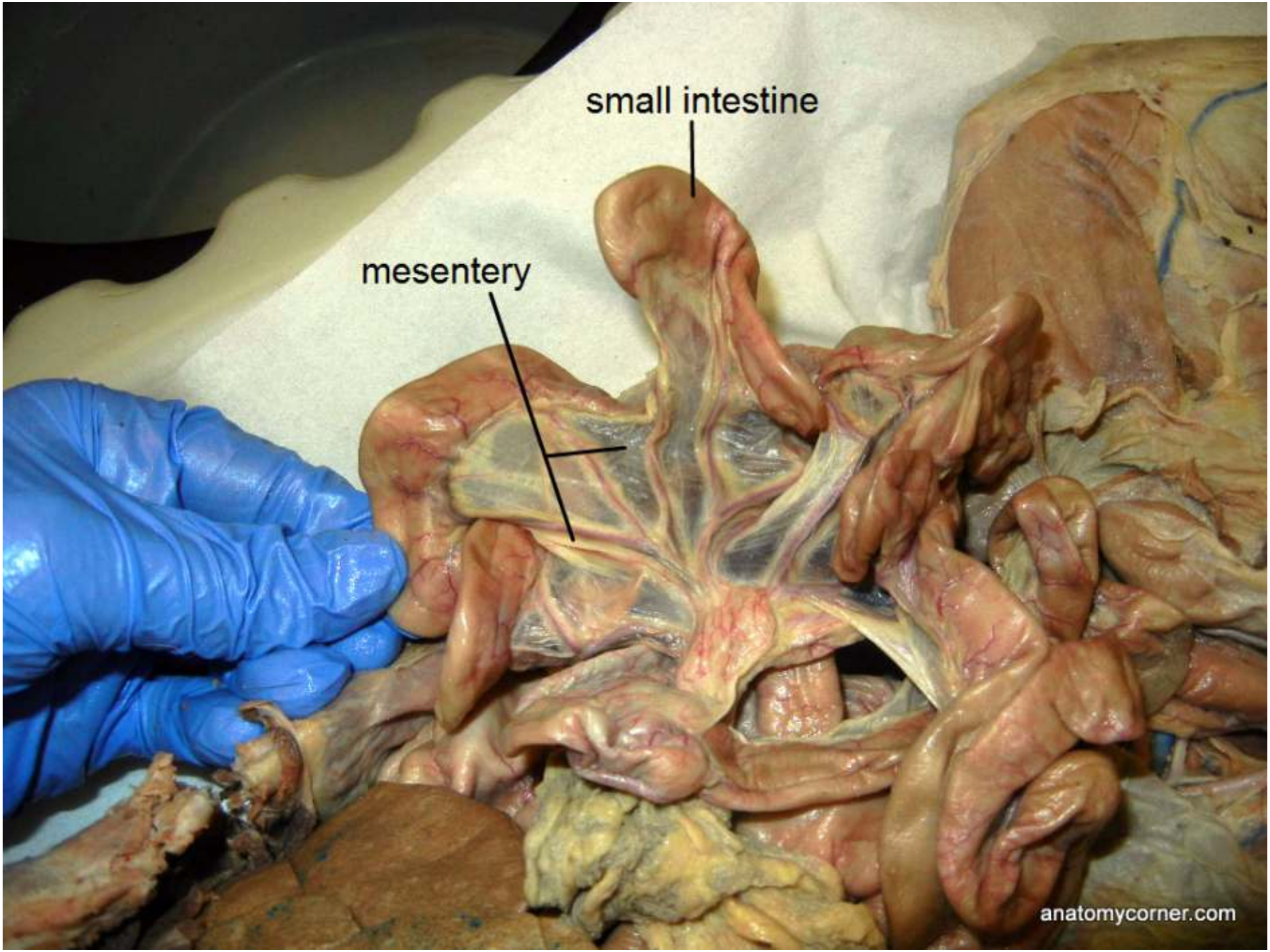
small intestine
mesentery
anatomycorner.com